# Database of questions for the Medical-Dental Final Examination (LDEK)

#### Part 1

## Surgical stomatology

Modified 18.12.2023

#### Pytanie nr 1

Indicate the true statement regarding the use of general antibiotic therapy in the course of chronic osteitis:

A. exacerbation of the condition constitutes the indication.

B. patient's poor condition is the indication.

**C.** it is a supportive therapy in the course of hyperbaric oxygen therapy.

**D.** in chronic osteitis, the primary method of administering antibiotics is their local implantation; there are no indications for general therapy.

E. true answers are A and B.

#### Pytanie nr 2

Which of the following symptoms **is not** observed in the course of mumps (acute viral inflammation of the parotid gland)?

- **A.** hypersalivation.
- **B.** trismus.
- C. high fever.
- **D.** painful edema of the gland.
- **E.** face asymmetry.

#### Pytanie nr 3

An indication for tumour radiotherapy in the area of the oral cavity is:

- 1) melanoma;
- 2) embryonal rhabdomyosarcoma;

3) solid carcinoma;
4) myeloma;
5) biologically inoperable carcinoma.
The correct answer is:
<b>A.</b> 1,2,3.
<b>B.</b> 1,3,5.
<b>C.</b> 2,3,5.
<b>D.</b> 3,4,5.
<b>E.</b> 2,3,4,5.
Pytanie nr <b>4</b>
Which type of ameloblastoma is characterized by the recurrence rate of 10 to 25% after applying the aggressive method of treatment?
A. solid/multicystic.
B. unicystic.
C. desmoplastic.
<b>D.</b> peripheral/extraosseous.
E. metastasising/malignant.
Pytanie nr <b>5</b>
One of the complications after a nerve block (especially when using articaine) is reversible or permanent anesthetized nerve paresthesia. The nerve that is most commonly subjected to such a complication, is:
A. lingual nerve.
B. inferior alveolar nerve.
C. mental nerve.
D. infraorbital nerve.
E. lower posterior alveolar nerve.

Clinical symptoms of a developing radicular cyst include:
A. crepitus when palpating.
B. pain.
C. shimmying.
<b>D.</b> displacement of the teeth in convergence of the crowns.
E. all of the above.
Pytanie nr <b>10</b>
The incisive canal cyst most often develops in:
<b>A.</b> women between 6 <sup>th</sup> and 7 <sup>th</sup> decade of life.
<b>B.</b> men between 4th and 6th decade of life.
C. male children.
<b>D.</b> adolescents of both sexes.
E. elderly people, in equal proportion of women and men.
Pytanie nr <b>11</b>
Ibuprofen is classified as:
A. mild non-steroidal anti-inflammatory drugs with a short half-life.
<b>B.</b> NSAID of a moderate potency and half-life.
C. strong NSAID of a short half-life.
<b>D.</b> strong NSAID of a long half-life.
E. opioid painkillers.
Pytanie nr 12
Indicate the referential values of the hemostatic system before tooth extraction:  1) bleeding time (Ivy method) < 8 minutes;

2) thrombocytes count = 150.000-300.000/mm<sup>3</sup>;

4) PT= 37-46 seconds.	
The correct answer is:	
<b>A.</b> only 2.	
<b>B.</b> 2,3,4.	
<b>C.</b> 1,2.	
<b>D.</b> only 1.	
<b>E.</b> 1,3.	
	Pytanie nr 13
The first-line antibiotics used in pregrinfections include:  1) 1st generation of cephalosporins; 2) 2nd generation of cephalosporins; 3) 3rd generation of cephalosporins; 4) 4th generation of cephalosporins; 5) amoxicillin. The correct answer is:  A. all the above.  B. 1,5.  C. 2,5.  D. only 4.	nant and breast-feeding women with odontogenic
E. only 5.	
	Pytanie nr <b>14</b>
Indicate the true statements concern  1) the most common location of the r body, in the area of premolars and m	nyxoma is the lateral fragment of the mandible

4) radiological image of the maxillary odontogenic myxoma looks like frosted glass, which imitates the presence of a fibro-osseous lesion;

3) it is a semi-malignant tumor with high recurrence rates and common cases of

5) characteristic feature of the odontogenic myxoma is lack of the capsule.

2) it does not develop in toothless fragments of the jaws;

malignant transformation into myxosarcoma;

The correct answer is:

3) APTT= 14-16 seconds;

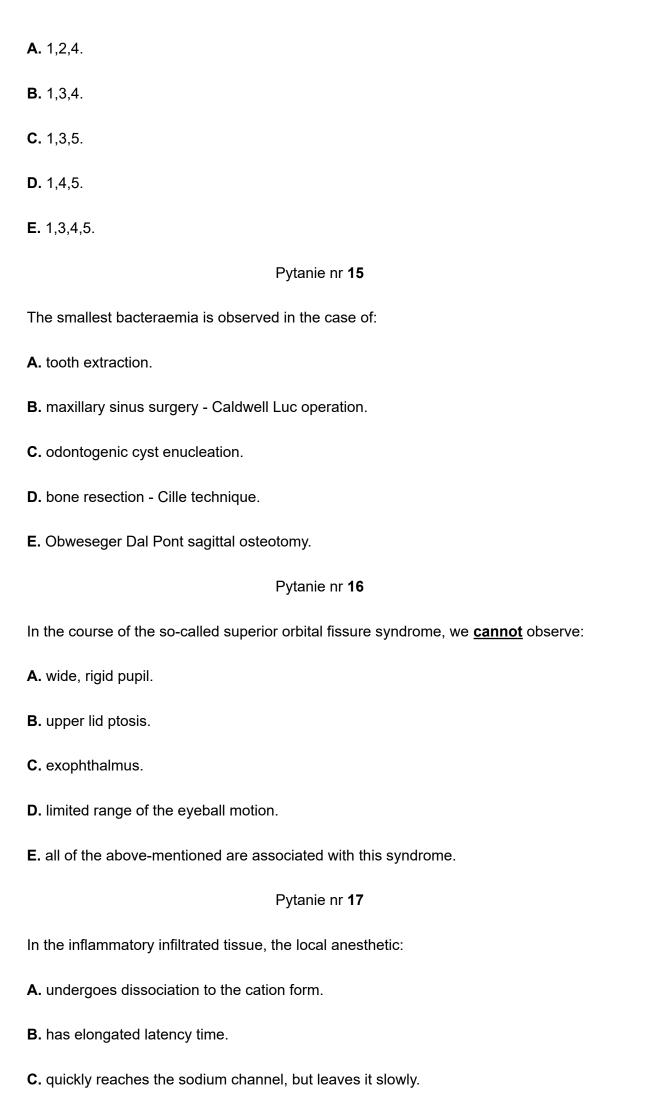

<b>D.</b> it blocks only the potassium channel.
E. it starts working faster, but works shorter than in healthy tissues.
Pytanie nr 18
Which of the following antiseptics is the most effective in post-extraction bacteraemia?
A. chlorhexidine.
B. isopropanol.
C. iodopovidone.
D. triclosan.
E. cetylpyridinium chloride.
Pytanie nr <b>19</b>
The destructive methods of haemangioma treatment <b>do not</b> include:
A. obliteration.
B. intratumoral ligation.
C. cryotherapy.
D. selective embolization.
E. B and D are correct.
Pytanie nr <b>20</b>
In the case of an adult patient at risk of developing infectious endocarditis, who is allergic to amoxicillin, you should administer:
A. azithromycin 350 mg per os.
<b>B.</b> clarithromycin 250 mg p.o.
C. cefadroxil 1000 mg p.o.
<b>D.</b> clindamycin 600 mg p.o.
E. cefazolin 2000 mg p.o.

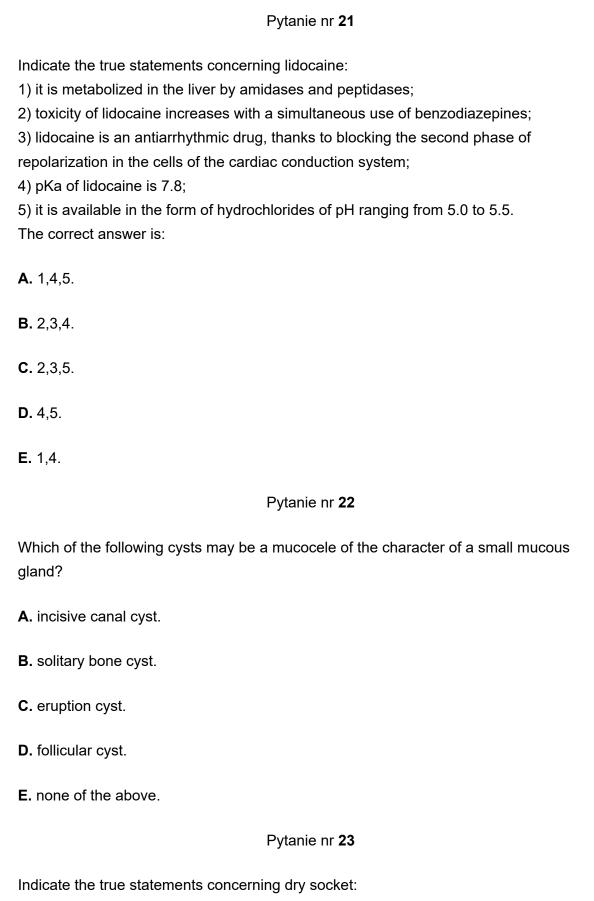

- 1) it is an inflammation developing on the second or third day after the surgery;
- 2) there is an inflammation in the surroundings of the alveolus;
- 3) it is caused by a disintegration of fibrin in the clot due to a release of tissue inhibitors (such as the XA factor);
- 4) systematic diseases such as diabetes, B, C, D or K vitamin deficiency, atherosclerosis may predispose to dry socket.

The correct answer is:

<b>A.</b> 1,3,4.
<b>B.</b> 1,3.
<b>C.</b> 2,3,4.
<b>D.</b> 1,4.
<b>E.</b> 3,4.
Pytanie nr <b>24</b>
Indicate the true statements concerning the development of the radicular cyst (RC):  1) size increase of the soft-tissue cyst in the bone structure is related to the prostaglandin synthesis by the cyst cells, which is responsible for bone resorption;  2) determinants of RC development initiation are bacterial exotoxins released by bacteria, activating the biochemical activity of EGFR;  3) theory of malnutrition states that the nutrition of epithelial bands proliferating in various directions becomes poorer and poorer;  4) in 85% of cases, the process of transition of the apical granuloma into the structures of cyst is a response to an infectious factor.  The correct answer is:
<b>A.</b> only 1.
<b>B.</b> 1,2,3.
<b>C.</b> 2,4.
<b>D.</b> 2,3,4.
E. none of the above
Pytanie nr <b>25</b>
Which of the following is not considered as a cause of temporomandibular arthopathy?
A. trauma.
B. allergy.
C. inflammation.
D. neuro-muscular factor.
E. impaired physiological regeneration in elderly patients.

The histological image of changes in the bone in the case of cherubism is identical to:

- A. bone dysplasia.
- **B.** intraosseous gigantocellular lesion.
- C. ossifying fibroma.
- **D.** odontogenic fibroma.
- E. none of the above.

#### Pytanie nr 27

Wegener's granulomatosis is:

- **A.** benign damage to the bone, in which an infiltration of proliferating reticulohistic elements is observed.
- **B.** medical condition in which cholesterol lipidosis in multiple histiocytes is observed.
- **C.** medical condition characterized by the development and growth of granulation tissue in the paranasal sinuses, nasal cavity, pharynx and upper respiratory tract. The granulation tissue occurs with inflammation of blood vessels.
- **D.** medical condition that is a result of parathormone hypersecretion or is related to the presence of parathyroid adenoma.
- E. none of the above.

#### Pytanie nr 28

Indicate the true statements regarding antibiotic prophylaxis before surgical treatment:

- 1) it is unnecessary after infectious endocarditis;
- 2) it is recommended in patients with an artificial tricuspid valve;
- 3) 2 mg of amoxicillin per os are administered 30-60 minutes before the treatment;
- 4) prosthetic and orthodontic treatment do not require this prophylaxis;
- 5) in the case of an allergy to amoxicillin, ampicillin is administered.

The correct answer is:

- **A.** 2,3,4.
- **B.** 2,4.

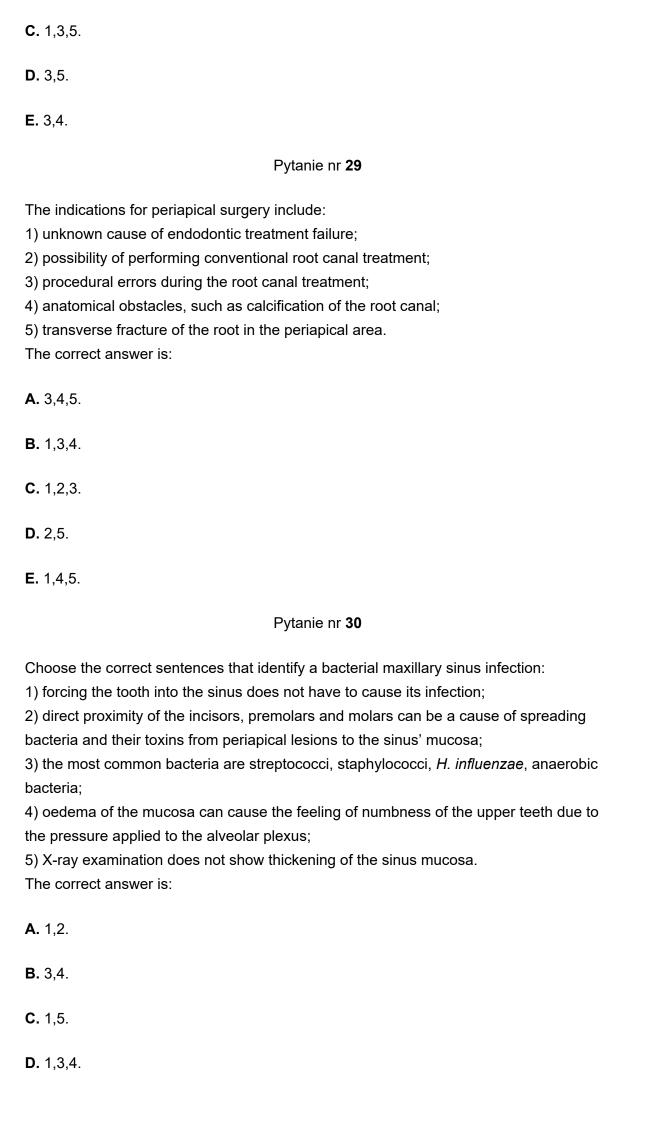

Indicate the method for conservative treatment of the keratocystic odontogenic tumor:

- **A.** tumor enucleation followed by chemical curettage with the use of Carnoy's solution.
- **B.** tumor enucleation with cryodestruction.
- **C.** marsupialisation.
- **D.** two-phase treatment (decompression of the tumor and then complete enucleation).
- **E.** C and D are correct.

#### Pytanie nr 32

Indicate <u>the false</u> statement concerning the management of a patient in the case of a grand mal seizure:

- A. remove all the instruments and dressings from the oral cavity.
- **B.** place the patient in the Trendelenburg position and protect them from an additional trauma.
- **C.** the tongue must be protected from biting by securing an elastic buffer between the arches, such as a bandage.
- **D.** anti-seizure medication should be administered, the drug of choice is diazepam, it should be administered iv, or if it is impossible intramuscularly.
- **E.** further steps should include transporting the patient to the hospital, preferably to the neurological ward.

#### Pytanie nr 33

Indicate the characteristic feature of monostotic fibrous dysplasia:

- **A.** it is most often diagnosed in the first decade of life.
- **B.** more often occurs in females.
- C. 3/4 of the cases concerns the maxilla.
- **D.** true answers are A and C.
- **E.** true answers are B and C.

Which of the following is the most common indication for surgical extraction of lower third molars? A. caries of the second or third lower molar. **B.** complications of inflammation.

C. follicular cysts.

**D.** crowding of incisors.

E. A. B are true.

#### Pytanie nr 35

Indicate the true statements concerning Hoigne syndrome:

- 1) it is a complication of the intravenous administration of procaine penicillin;
- 2) it manifests with blood pressure elevation, bradycardia and hyperventilation that are followed by vomiting and marked pupil dilation;
- 3) symptoms subside spontaneously after 30 to 60 minutes or after steroid administration;
- 4) Hoigne symptom in medical history is a contraindication to penicillin administration. The correct answer is:

**A.** 1,2.

**B.** 1,2,4.

**C.** only 2.

**D.** only 1.

**E.** 1,2,3.

#### Pytanie nr 36

Indications for surgical treatment in patients with tuberculosis include:

- 1) colliquative tuberculosis the evacuation of cold abscesses;
- 2) chronic solitary type tuberculosis of lymph nodes the removal of lymph nodes;
- 3) tuberculous osteomyelitis the enucleation of limited lesions and the removal of sequestra.

The correct answer is:

**A.** only 1.

<b>B.</b> 1,2.
<b>C.</b> 2,3.
<b>D.</b> all the above.
E. only 3.
Pytanie nr 37
Which of the following lesions <b>is not</b> an indication for a radical treatment of maxilla and mandible bone loss:  1) unicystic intramural ameloblastoma;  2) keratocystic odontogenic tumour, orthokeratotic type;  3) desmoplastic ameloblastoma of the mandible;  4) unicystic ameloblastoma, luminal type, with the lamina dura perforation.  The correct answer is:
<b>A.</b> only 2.
<b>B.</b> 1,2.
<b>C.</b> 2,4.
<b>D.</b> 1,2,4.
<b>E.</b> 2,3,4.
Pytanie nr 38
The second stage of bone loss according to Harris and coworkers' classification is characterized by:  1) advanced loss with sufficient amount of bone for implantation, but with a bad quality of bone;  2) advanced loss with insufficient amount of bone for implantation;  3) complex losses located in the anterior part of the maxilla with very high esthetic demands;  4) losses with optimum amount of buccal bone plate and surrounding soft tissue.  The correct answer is:
<b>A.</b> only 1.
B. only 2.
C. only 3.

O. only 4.
<b>Ξ.</b> 1,2.
Pytanie nr 39
ndicate the true statements concerning Sjögren's syndrome:  1) oedema of parotid glands occurs more often in the secondary syndrome;  2) female predilection is observed;  3) it occurs as a result of immunoregulation disorders, which in turn cause monocyte infiltration;  4) its symptoms are: xerophthalmia, xerostomia and conjunctive tissue inflammation;  5) serological examination reveals anti-plasmatic antibodies.  The correct answer is:
<b>A.</b> 1,2,4.
<b>3.</b> 2,3,4.
<b>C.</b> 2,4.
<b>D.</b> 2,4,5.
E. all the above.
Pytanie nr <b>40</b>
The therapeutic indications for the removal of the impacted lower third molar include:  1) functional uselessness;  2) impacted third lower molar located in the line or near the line of the fracture;  3) recurring inflammations;  4) follicular cysts developing around the crown of the unerupted lower third molar;  5) caries in the third or second molar;  6) neuralgic pain.  The correct answer is:
A. all the above.
<b>3.</b> 1,2,5,6.
<b>C.</b> 2,4,6.
<b>D.</b> 3,4,5,6.
<b>Ξ.</b> 1,5.

Indicate the contraindication to the curettage of post-extraction alveolus:
A. no periapical lesion visible on radiogram.
B. acute purulent infection of the periodontal membrane.
C. extraction of teeth with vital pulp.
<b>D.</b> B and C are true.
E. A, B and C are true.
Pytanie nr <b>42</b>
A surgical wound related to the oral mucosa incision in compliance with aseptic handling is known as:
A. clean.
B. clean-contaminated.
C. contaminated.
<b>D.</b> dirty.
E. infected.
Pytanie nr <b>43</b>
Indicate <b>the false</b> statement concerning the radiographic image of an aneurysmal bone cyst:
A. OPG shows ballooning bone expansion, without clearly indicated sclerotic margins.
<b>B.</b> CT shows a lesion of partial cystic and reticular pattern, with visible bony septa.
C. angiography shows multiple abnormal vascular branches.
<b>D.</b> MRI demonstrates the structure of "soap bubble" and "honeycomb".
<b>E.</b> in the case of scintigraphy the distinct feature is a strong detection of Tc-99m tracer.
Pytanie nr <b>44</b>
The features of malignant neoplasm include:

2) histologic immaturity with small deviations from the norm;

1) no cellular atypia;

3) fast and infiltrating growth;
4) tendency for retrogressive changes (necrosis, ulceration);
5) no capsule.
The correct answer is:
<b>A.</b> 1,3,5.
<b>B.</b> 2,3,4.
<b>C.</b> 2,3,5.
<b>D.</b> 3,4,5.
<b>E.</b> 2,3,4,5.
Pytanie nr <b>45</b>
Indicate the true statements concerning the Partsch I method of surgical cyst treatment:  1) this method consists in marsupialization, and is the first part of the treatment (along with subsequent sampling of the material for histhopathological examination);  2) the indication for 2 stage Partsch treatment is a large diameter of the cyst;  3) the obturator maintains the opening in the bone, created during the first stage of the treatment;  4) indication for 2 stage cyst treatment are inter alia some odontogenic cysts in children (sparing germs of the causal tooth and adjacent teeth);  5) it is 1 stage surgery of cyst enucleation.  The correct answer is:
<b>A.</b> 1,2,3.
<b>B.</b> 1,2,3,4.
<b>C.</b> 1,3,4.
<b>D.</b> only 5.
<b>E.</b> 1,3.
Pytanie nr <b>46</b>
The complications which may occur after a prophylactic removal of an impacted lower third molar include:  1) dry socket;

The correct answer is:

3) injury of the lingual nerve.

2) injury of the inferior alveolar nerve;

A. only 1.	
B. only 2.	
<b>C.</b> 1,2.	
<b>D.</b> 1,3.	
E. all the above.	
Pytanie nr <b>47</b>	
Extraoral incision "below the angle of the mandible" is performed in the following abscess:	
A. submandibular.	
B. submasseteric.	
C. subtemporal.	
<b>D.</b> A and B are correct.	
E. A and C are correct.	
Pytanie nr 48	
In most cases its course is asymptomatic. It is located only in the fundus of the maxillary sinus. The radiological image of this lesion is often described as the <i>setting sun symptom</i> . The above description is related to:	
A. mucocele of the maxillary sinus.	
B. retention cyst of the maxillary sinus.	
C. pseudocyst of the maxillary sinus.	
<b>D.</b> post-operative cyst of the maxillary sinus.	
E. radicular cyst of the maxillary molars.	
Pytanie nr <b>49</b>	
Which of the following symptoms may be expected during acute osteitis of the mandible?	

1) pronounced idiopathic and provoked tenderness of the teeth located in front of the

focus in the arch;

2) presence of sequestra in the radiological image;
3) the Shilling test shifted to the right;
4) decrease in the CRP level.  The correct answer is:
The correct answer is.
<b>A.</b> 1,3.
<b>B.</b> 2,4.
C. only 1.
<b>D.</b> only 3.
<b>E.</b> 1,2.
Pytanie nr <b>50</b>
Choose the sentence that correctly describes Scheff's handle of the extraction forceps:
<b>A.</b> hold from the top, the hand in the supination position, the thumb and index finger grab one handle, the third finger is pressed between the handles, the fourth and fifth on the inside of the other handle.
<b>B.</b> hold from below, the hand in the supination position, the index finger and the third grasp one handle, the fourth and fifth grasp the other handle and the thumb penetrates between the handles and opens them.
<b>C.</b> hold from the top, the hand in the pronation position, one handle is grasped by the thumb and index finger, the third finger presses between the handles, the fourth and fifth from the outside of the other handle.
<b>D.</b> hold from below, the hand in the supination position, the index finger and the third one grasp one handle, the thumb grasps the other handle, and the thumb's pad is located between the handles near the hinge, the fourth and fifth penetrate between handles opening them.
<b>E.</b> hold from the bottom, the hand in the supination position, one of the handles is grasped with the thumb and index finger, the third finger presses between the handles, the fourth and fifth from the outside of the other handle.
Pytanie nr <b>51</b>

The methods of oro-antral communication closure include:

1) Skaloud's surgery;

4) Dominic's surgery;

2) Wassmund-Borusiewicz technique;

3) Lautenschlaeger's surgery;

5) Zange technique.
The correct answer is:
<b>A.</b> 1,2,5.
<b>B.</b> 2,5.
<b>C.</b> 1,3,4.
<b>D.</b> 2,3,5.
<b>E.</b> 2,4,5.
Pytanie nr <b>52</b>
Indicate the false statement concerning fibro-odontoma:
A. clinical course of fibro-odontoma is almost identical to the ameloblastic fibroma.
<b>B.</b> treatment of choice is an enucleation of the tumor with a subsequent excavation of the surrounding bone.
<b>C.</b> histogenesis, radiological image and tendency for relapse of fibro-odontoma are similar to those of ameloblastic fibroma.
<b>D.</b> the most common location of fibro-odontoma is the lateral part of the mandible.
<b>E.</b> the tumor is often accompanied by an impacted tooth, which might be responsible for false diagnosis of follicular cyst.
Pytanie nr <b>53</b>
The measurement of trismus can be performed by measuring the opening of the mouth in the midline between the lower and upper incisors using fingers. Indicate the true statement concerning the trismus degree:
<b>A.</b> first stage of trismus is the inability to insert 3 fingers by the dentist between the upper and lower incisors.
<b>B.</b> first stage of trismus is the inability to insert 1 finger by the dentist between the upper and lower incisors.
<b>C.</b> second stage of trismus is the inability to insert 2 fingers by the dentist between the upper and lower incisors.
<b>D.</b> third stage of trismus is the inability to insert 3 fingers by the dentist between the

upper and lower incisors.

**E.** none of the above. Pytanie nr 54 Horner syndrome is a complication which may occur after: A. inferior alveolar nerve block (mandibular foramen). B. incisive canal nerve block. C. infraorbital nerve block. **D.** maxillary tuberosity nerve block (posterior superior alveolar n. b.). **E.** greater palatine nerve block. Pytanie nr 55 The gold standard regarding bone and bone replacement materials is: A. autogenic graft. B. xenogenic graft. C. allogeneic graft. **D.** alloplastic graft. E. there is no such material. Pytanie nr 56 Indicate the true statements concerning nasopharyngeal cyst: 1) it shows male predilection; 2) CT is the visualization method of choice; 3) it is a developmental cyst; 4) the result of aspiration biopsy is characteristic and crucial for diagnosis; 5) alternative method of treatment is the marsupialization by the transnasal access. The correct answer is: **A.** 1,2,3. **B.** 2,3,4.

**D.** 1,2,3,5.

C. 2,3,5.

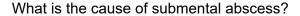

- 1) inflammation of the lower incisors' area;
- 2) inflammation of the lingual lymph nodes;
- 3) inflammation from the sublingual space;
- 4) inflammation of the lower canines' area;
- 5) inflammation from the submandibular space;
- 6) inflammation of the submandibular lymph nodes;
- 7) inflammation of the submental lymph nodes.

The correct answer is:

- **A.** 1,2,3,4.
- **B.** 1,2,4,5.
- **C.** 1,3,4,6.
- **D.** 1,3,6,7.
- **E.** 1,4,6,7.

#### Pytanie nr 58

Cherubism is a symmetrical, usually bilateral, distension involving the bones of the face, causing the characteristic prominence. Indicate the correct descriptions of the severity of changes according to Marck and Kudryk scale:

- 1) grade 1 bilateral involvement of rami of the mandible;
- 2) grade 2 bilateral involvement of rami of the mandible and one of the maxillary tuberosities;
- 3) grade 3 massive involvement of the entire maxilla and mandible except for the coronoid processes;
- 4) grade 3 massive involvement of the entire maxilla and mandible;
- 5) grade 4 as in grade 3 plus the involvement of the orbits with ocular disturbances. The correct answer is:
- **A.** 1,2,3,5.
- **B.** 1,5.
- **C.** 2,4,5.
- **D.** 2,3,4.

The symptoms of acute maxilla inflammation <b>do not</b> include:
A. acute pain of the inflamed bone.
<b>B.</b> intensive reaction of the surrounding lymph nodes.
C. segmental instability of the teeth.
<b>D.</b> Vincent's symptom.
E. presence of purulent gingival fistulas.
Pytanie nr <b>60</b>
Indicate the method of treatment of eruption cyst:
A. marsupialization.
B. enucleation of the cyst.
C. two stage treatment - marsupialisation and subsequent cystectomy.
<b>D.</b> decompression and drainage.
E. this cyst does not require treatment, as it subsides by itself.
Pytanie nr <b>61</b>
Trauner's procedure:
A. is used in the treatment of an intraosseous abscess in a multirooted tooth.
<b>B.</b> consists in trepanation of the single rooted tooth pulp chamber.
<b>C.</b> consists in lowering the attachments of the mouth floor in order to sustain the denture.
<b>D.</b> is also called the decortication procedure.
E. true answers are A and D.

Pytanie nr 62

Indicate the true statements concerning lip cancer:

- 1) treatment consists in freezing the lesion if it is less than 2 cm, or in lip excision, if the lesion involves more than a half of the lip and the stage is T1;
- 2) treatment consists in the V excision with a reconstruction or brachytherapy if the lesion does not infiltrate and is < 0,5 cm in size and the stage is T1;
- 3) location of the cancer in the angle of the mouth, just as infiltration of the angle of the mandible, is a contraindication to brachytherapy and/or teletherapy,
- 4) metastases of lip cancer occur in 10% of patients, and that is why elective lymph node resection is not performed;
- 5) lip cancer is usually a squamous cell carcinoma of medium (G2) or low (G3) differentiation grade.

The correct answer is:

- **A.** 1,2,3.
- **B.** 2,4.
- C. 2,4,5.
- **D.** 3,4.
- **E.** 1,4,5.

#### Pytanie nr 63

Which of the following clinical pictures may be diagnosed as Gorlin-Goltz syndrome?

- 1) a 19-year-old woman with a focal skin lesion of basal cell carcinoma, the average degree of hypertelorism, ovary fibroma;
- 2) a 23-year-old man, whose sister was diagnosed with Gorlin-Goltz syndrome medulloblastoma, Sprengel's deformity;
- 3) a 50-year-old woman presenting with three depressions on the plantar surface of the left foot, calcification of one of the laminae of the cerebral falx, syndactylia;
- 4) a 12-year-old boy with fused ribs, histologically confirmed presence of two keratinizing cystic tumors of the jaws, cephalomegaly;
- 5) a 32-year-old woman with fibromas of the ovary, accentuation of the frontal bone, cheiloschisis.

The correct answer is:

- **A.** 2,5.
- **B.** 3,5.
- **C.** 1,4.
- **D.** 2,4.
- **E.** 1,2.

Indicate the false statement concerning penicillin antibiotics:
<b>A.</b> common feature of all antibiotics of this group is a $\beta$ -lactam ring fused to thiazolidine, thus creating the so-called penam.
B. natural penicillins are produced biosynthetically.
C. benzylpenicillin is administered enterally and parenterally.
<b>D.</b> procaine penicillin is a combination of benzylpenicillin and procaine.
E. all aminopenicillins, including amoxicillin, are beta-lactamase sensitive.
Pytanie nr <b>65</b>
The indication for chemical curettage, after histopathological examination and enucleation of the lesion, is:
A. parakeratotic KCOT with buccal lamina perforation.
<b>B.</b> ortokeratotic KCOT with intact the lamina dura.
<b>C.</b> desmoplastic unicystic ameloblastoma with intact the lamina dura, located in the mandible.
<b>D.</b> multicystic ameloblastoma of a small size, located in the mandible, without lamina dura perforation.
E. B, C and D are correct.
Pytanie nr <b>66</b>
According to the 1997 guidelines by the American Heart Association in patients with the high risk of infective endocarditis, antibiotic prophylaxis <b>is not</b> obligatory before:
A. tooth extraction.
B. root planing.
C. intraligamentary anesthesia.
D. apicoectomy.

E. nerve block.

Indications for general antibiotic treatment are:
1) actinomycosis;
2) tuberculosis;
3) abscess of canine fossa;
4) chronic, limited osteomyelitis;
5) palatal abscess;
6) cancrum oris;
7) thrombophlebitis.
The correct answer is:
<b>A.</b> 1,2,3,7.
<b>B.</b> 1,3,5,7.
<b>C.</b> 1,3,6,7.
<b>D.</b> 1,3,5,6,7.
<b>E.</b> 1,3,4,5,6,7.
Pytanie nr 68
Paralysis of the facial nerve (VII) does not occur in:
A. Moebius syndrome.
<b>B.</b> Guillain-Barre syndrome.
C. Melkersson-Rozenthal syndrome.
D. Arnold-Chiari malformation.
E. facial paralysis occurs in all the above mentioned conditions.
Pytanie nr <b>69</b>
Selective embolization is one of the methods of haemangioma treatment. Choose the true statement characterizing this method:
<b>A.</b> it consists in an intra-tumour application of steroid hormones, as a result of which the tumour undergoes involution - probably because of their antianabolic effect on the tumour and afferent vessels

**B.** it consists in injecting the haemangioma with agents causing sclerosis of the tumour.

C. it is classified as a destructive method.
<b>D.</b> it should not be used as a an independent method, but it should come before the excision of haemangioma, in order to decrease blood loss during the surgery.
E. true answers are B and D.
Pytanie nr <b>70</b>
Diplopia is an important pathologic symptom in the course of:
A. zygomaticomaxillary complex fracture.
B. orbital blowout fracture.
C. superior orbital fissure syndrome.
<b>D.</b> A and B are true.
E. A, B and C are true.
Pytanie nr <b>71</b>
Indicate the true sentences concerning Hoigne's syndrome:  1) it manifests in hypotension and bradycardia due to the microclots in cerebral and pulmonary vessels;  2) it appears after intravenous administration of procaine penicillin;  3) previous occurrence of this syndrome is a contraindication to repeat administration of procaine penicillin;  4) the symptoms usually disappear spontaneously within 15 to 20 minutes.  The correct answer is:
<b>A.</b> only 2.
<b>B.</b> 1,2.
<b>C.</b> 1,3.
<b>D.</b> 2,3.
<b>E.</b> 2,4.
Pytanie nr <b>72</b>
The cause of postextractional bleeding might be:

2) cirrhosis;

3) anticoagulants from the gatran group;
4) thrombocytopenia;
5) Rendu-Osler-Weber syndrome.
The correct answer is:
<b>A.</b> 1,2.
<b>B.</b> 1,2,5.
<b>C.</b> 1,4,5.
<b>D.</b> 1,2,4,5.
E. all the above.
Pytanie nr <b>73</b>
Antibiotic therapy in the treatment of osteoradionecrosis is used in:
A. aseptic necrosis.
B. coexistence of inflammatory reaction.
C. septic necrosis without inflammatory reaction.
D. septic and aseptic necrosis.
E. aseptic necrosis with inflammatory reaction.
Pytanie nr <b>74</b>
Prior to extracting decayed teeth 84 and 85 in a 6-year-old child weighing 20 kg, suffering from hypetrophic cardiomyopathy, one should first administer:
A. 1 g of amoxycyline.
B. 2 g of amoxycyline.
C. 600 mg of clindamycin.
<b>D.</b> 500 mg of azithromycin.
E. such a patient does not require antibiotic therapy.
Pytanie nr <b>75</b>
Indicate the correct statement concerning the extraoral technique of the inferior alveolar nerve block:

middle of its height;
2) needle should be inserted up to 4 cm;
3) direction of the needle advancement is the line connecting the angle of the mouth
with the point of insertion;
4) nerve block is acquired by advancing the insertion by 1 cm;  5) additionally the posterior superior alveolar perve block is achieved.
5) additionally the posterior superior alveolar nerve block is achieved.  The correct answer is:
The correct answer is.
<b>A.</b> 1,3,4.
<b>B.</b> 3,4,5.
<b>C.</b> 1,2,4.
<b>D.</b> 1,2,3.
<b>E.</b> 2,4,5.
Pytanie nr <b>76</b>
An absolute contraindication to tooth extraction is:
A. lip herpes.
<b>B.</b> tooth located in the mass of a malignant tumour.
C. ulcerative gingivitis.
<b>D.</b> arterial hypertension.
E. none of the above.
Pytanie nr <b>77</b>
The possible causes of lymphadenopathy include:
1) bacterial, viral, protozoan and fungal infections;
2) autoimmune, allergic, metabolic and storage diseases;
<ul><li>3) lymphoma, leukemia, histiocytosis and tumor metastasis;</li><li>4) endocrinopathies, sarcoidosis, reactive inflammation of lymph nodes and Kawasaki</li></ul>
disease;
5) skin reactions, serum sickness, drug-induced adverse reactions;
6) excessive exercise, calcification or post-infection hyalinosis.
The correct answer is:
<b>A.</b> 1,3.

1) point of needle insertion is behind the posterior rim of the mandibular ramus, in the

<b>C.</b> 1,2,5,6.
<b>D.</b> 1,2,3,4,5.
E. all the above.
Pytanie nr <b>78</b>
The mental nerve block allows performing a painless procedure in the area of:
A. lower lip.
B. lower incisors.
C. lower premolars.
<b>D.</b> A and B are correct.
E. A, B and C are correct.
Pytanie nr <b>79</b>
Artery vessel damage can occur as a complication of:  1) tuberosity nerve block;  2) Weissbrem injection for the inferior alveolar nerve block;  3) Meissner injection for the inferior alveolar nerve block;  4) intranasal nasopalatine nerve block technique.  The correct answer is:
<b>A.</b> 1,2.
<b>B.</b> 1,3.
<b>C.</b> 2,3.
<b>D.</b> 2,3,4.
E. only 3.
Pytanie nr 80
Indicate the false statement concerning the straight forceps of the Tomes-Berten set:
A. they are used for extracting upper incisors and canines.

**B.** axes of beaks, hinge and handles form a straight line.

**B.** 1,3,5.

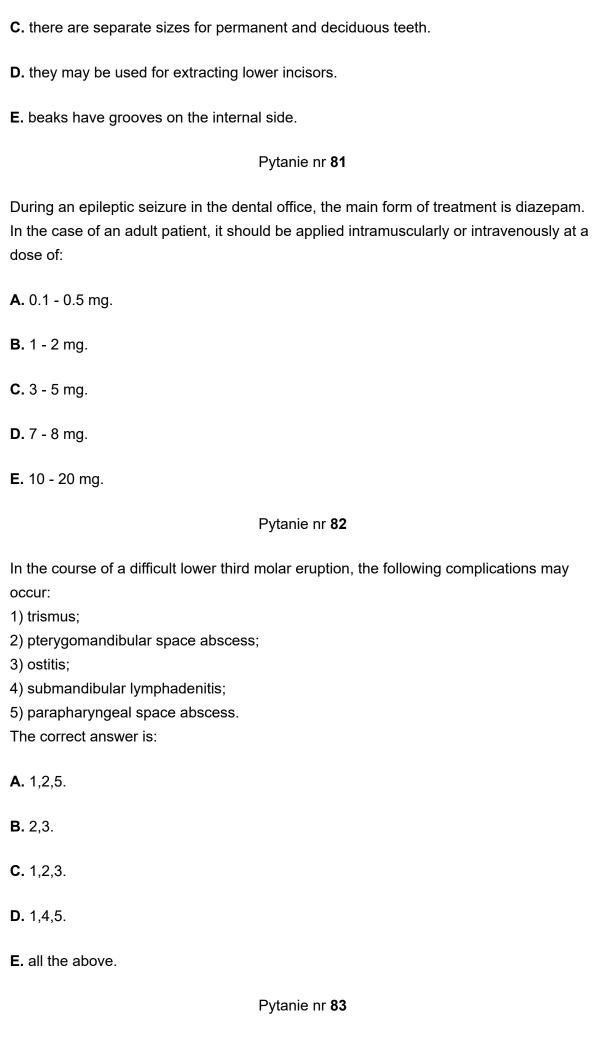

Deferred implantation is performed:

**A.** up to the 8<sup>th</sup> day after the extraction. **B.** up to 2 weeks after the extraction. C. 2 to 4 weeks after the extraction. **D.** 2 to 12 weeks after the extraction. E. 12 to 28 weeks after the extraction. Pytanie nr 84 The indications for the removal of clinically and radiologically symptomless third molars after assessing the post-operational risk, include: 1) preventive removal (for example, insufficient availability of medical care, functional uselessness, and so on); 2) resorption of adjacent teeth; 3) general anesthesia performed due to other reasons, in other words to avoid consecutive anesthesia; 4) teeth in the fissure of a fracture, which impedes the treatment; 5) scheduling prosthesis which in the future may lead to secondary eruption caused by a further atrophy of the alveolar process or by excessive load with movable prosthetic restoration; 6) tooth meant for transplantation; 7) easing the orthodontic movement of the teeth or orthodontic retention; 8) first recognizable symptoms of secondary teeth overcrowding regarding the lower incisors, when there is no longer the possibility of the third molar eruption or its correct positioning due to the lack of space or translocation; 9) developmental lesions of the tooth. The correct answer is: **A.** 1,3,5,7,9. **B.** 2,4,6,8,9. **C.** 1,2,5,7,9. **D.** 2,4,6,7,9. **E.** 1,2,4,6,8. Pytanie nr 85 The complications after intraligamentary anesthesia may include:

1) tooth pain on biting;

2) swaying of the tooth;

3) pulpitis; 4) loss of the tooth;
5) periodental abscess.
The correct answer is:
<b>A.</b> 1,3.
<b>3.</b> 1,2,4.
<b>C.</b> 1,2,3.
<b>D.</b> 2,4,5.
E. 1,2,3,4.
Pytanie nr <b>86</b>
Transient or permanent paresthesia may be a complication of a nerve block. It is observed most frequently after anaesthesia performed with:
<b>A.</b> articaine.
B. lidocaine.
C. bupivacaine.
D. mepivacaine.
E. procaine.
Pytanie nr 87
The ability of the material to autonomously generate bone tissue is called:
A. osteoconduction.
B. osteoinduction.
C. osteostimulation.
D. osteoproliferation.
E. osteoallogenesis.
Pytanie nr 88

i ytaine iii **o**t

In order to extract the mesial root of tooth 37 fractured below the bone edge, one can use:

A. mesial Winter elevator.
3. distal Schlemmer elevator.
C. forceps for extracting lower roots.
D. Meissner forceps.
E. Berten elevator.
Pytanie nr 89
ndicate features characteristic of odontogenic myxoma:  1) ability to infiltrate the cranial base, when localized in the maxilla;  2) no connective tissue capsule, which handicaps surgical treatment;  3) capability of periodontopathy imitation;  4) frequent occurrence in adolescents;  5) involution of the tumour when administering pharmacological treatment (calcitonin, nterferon alpha-2).  The correct answer is:  A. 1,4,5.  B. 1,2,3.  C. 2,3,5.  D. 3,5.
E. 1,2,4.
Pytanie nr <b>90</b>
Choose the correct sentences describing the Partsch incision:  1) it is a semicircular incision, with its protuberance directed towards the vestibular fornix;  2) it assures the correct blood supply and wound regeneration;  3) it can shallow the vestibule;

4) it is used in the procedure of cystotomy performed along with apex resection;

5) it can be used for the extraction of retained teeth.

**A.** 1,2.

The correct answer is:

**B.** 2,4.

<b>C.</b> 2,5.
<b>D.</b> 2,3,4.
<b>E.</b> 1,2,3,5.
Pytanie nr <b>91</b>
Which of the following is a benign tumor of salivary glands?
A. Stewart's tumor.
B. Kuttner's tumor.
C. Stafne defect.
<b>D.</b> brown tumor.
E. none of the above.
Pytanie nr <b>92</b>
The group of tumors that might contain odontogenic epithelium and ectomesenchyme and can develop hard tissue structures, includes:  1) odontogenic tumor with shadow-cells;  2) cystic variant of the calcifying cystic odontogenic tumor;  3) extra-osseous variant of the calcifying cystic odontogenic tumor;  4) odontoameloblastoma;  5) calcifying epithelial odontogenic tumor.  The correct answer is:
<b>A.</b> 1,4,5.
<b>B.</b> 1,2,3,4.
<b>C.</b> 2,4.
<b>D.</b> 2,3,5.
E. all of the above.
Pytanie nr 93
The augmentation materials of an average rate of resorption include:

**A.** solid hydroxyapatites.

b. porous riyuroxyapatites.
C. bioactive glass.
D. autogenous materials.
E. all of the above.
Pytanie nr <b>94</b>
Dental procedures of intermediate bleeding risk include:  1) infiltration anesthesia;  2) nerve block;  3) uncomplicated extraction of a single tooth;  4) implant implantation;  5) subgingival scaling.  The correct answer is:
<b>A.</b> 1,3.
<b>B.</b> 1,3,5.
<b>C.</b> 2,3,4.
<b>D.</b> 2,3,5.
<b>E.</b> 2,3,4,5.
Pytanie nr <b>95</b>
The correct management in the case of an anterior mandibular luxation is:
A. repositioning and immobilization of the mandible without anaesthesia.
<b>B.</b> repositioning of the mandible after blocking the masseteric nerve, and subsequent immobilization.
C. repositioning the mandible in general anaesthesia and its subsequent immobilization.
<b>D.</b> true answers are A and B.
E. true answers are A, B and C.
Pytanie nr <b>96</b>

Chipped mug symptom (patient feels as if they were drinking from a chipped mug while in fact the mug is normal) may occur in the case of:

1) nerve block applying Jarzab method;
2) nerve block applying Bercher method;
3) acute inflammation of the mandible;
1) extra osseous/peripheral ameloblastoma of the mandible;
5) ameloblastic carcinoma.
Γhe correct answer is:
<b>A.</b> 1,2,3.
<b>3.</b> 1,2,5.
<b>C.</b> 1,3,5.
<b>D.</b> 3,4,5.
<b>Ξ.</b> 1,3,4,5.
Pytanie nr <b>97</b>
ndicate the true statements concerning dental treatment in pregnant women:  1) conservative treatment can be performed right away;  2) during local anesthesia it is necessary to aspirate every time;  3) surgical procedures should be performed with great care and only if really necessary;  4) best stage for performing extraction is the second trimester;  5) best stage for performing extraction is the third trimester.  The correct answer is:
<b>A.</b> 1,2,4.
<b>3.</b> 1,2,5.
<b>C.</b> 2,3,4.
<b>D.</b> 2,3,5.
<b>Ξ.</b> 1,2,3,4.
Pytanie nr 98
ndicate the true statements concerning the keratocystic odontogenic tumour (KCOT):  1) KCOT derives from the dental-forming epithelium, and its source could be remnants

- of the dental lamina and the cells of basal layers of the epithelial mucosa;
- 2) most often KCOTs are located in the mandible (according to various sources 65-83% of cases); half of them in the region of the angle;
- 3) KCOT located in the maxilla penetrates very slowly the maxillary sinus;
- 4) there are two basic types of KCOT developing intraosseously: parakeratotic and ortokeratotic;

5) in the beginning KCOT radiologically takes the form of a small, oval or circular
multilocular intraosseous clearing, which is poorly demarcated and has no distinct osteosclerotic sheath.
The correct answer is:
<b>A.</b> 1,2,3.
<b>B.</b> 2,3,4.
<b>C.</b> 2,5.
<b>D.</b> 3,5.
<b>E.</b> 1,2,4.
Pytanie nr <b>99</b>
In the assessment of maxillary sinus conditions before the closure of the oral-sinus connection after tooth extraction, one has to consider:
A. medical history concerning recent illnesses.
<b>B.</b> irrigation of the sinus with potassium permanganate.
C. radiological examination.
<b>D.</b> true answers are B and C.
<b>E.</b> true answers are A, B and C.
Pytanie nr <b>100</b>
Which of the following local anesthetics shows the best bone penetration?
A. lidocaine.
B. articaine.
C. bupivacaine.
D. mepivacaine.
E. prilocaine.
Pytanie nr <b>101</b>

The most frequent indication for the extraction of third molars is:

A. difficult dentition.
B. carious destruction.
C. orthodontic indication.
D. planned orthognatic surgery.
E. resorption of adjacent teeth.
Pytanie nr 102
The most common cause of anaphylactic shock in the dental office is the use of local anaesthetic. The characteristic triad of symptoms heralding anaphylactic shock is:
A. significant increase in blood pressure, seizures, inspiratory stridor.
<b>B.</b> significant increase in blood pressure, seizures, expiratory stridor.
C. significant decrease in blood pressure, generalized urticaria, stridor.
<b>D.</b> significant decrease in blood pressure, seizures, inspiratory stridor.
E. significant decrease in blood pressure, seizures, expiratory stridor.
Pytanie nr 103
Indications for bone resection <b>do not</b> include:
A. multicystic ameloblastoma of the mandible without lamina dura perforation.
B. adenomatoid odontogenic tumour.
C. recurrent aneurysmal cyst.
<b>D.</b> desmoplastic ameloblastoma of the mandible.
E. intramural unilocular ameloblastoma of the mandible with lamina dura intact.
Pytanie nr <b>104</b>
In a patient who has reported for a tooth extraction the following occurs application of local anaesthesia (2% lidocaine): anxiety, tingling sensation, tremor, muscle spasms and syncope. The cause of such a condition is:
A. anaphylactic shock.
B. relative overdose of the local anesthetic.

C. tachycardia.
<b>D.</b> absolute overdose of the local anesthetic.
E. hysterical reaction.
Pytanie nr <b>105</b>
Which of the following incisions can be used for performing a resection of the root apex?  1) Partsch's incision;  2) Pichler's arch incision;  3) Beauvis' incision;  4) vertical incision;  5) envelope incision.  The correct answer is:
<b>A.</b> 1,2.
<b>B.</b> 1,2,3.
<b>C.</b> 1,2,4.
<b>D.</b> 1,2,3,4.
<b>E.</b> 1,2,3,5.
Pytanie nr <b>106</b>
The surgery performed in the case of impacted teeth is:  1) bone contouring;  2) plastic surgery according to Dominic;  3) excision of the operculum;  4) tooth autotransplantation;  5) Lautenschlaeger surgery.  The correct answer is:
<b>A.</b> 1,2,3.
<b>B.</b> 1,2,5.
<b>C.</b> 2,3,4.

**D.** 2,3,5.

**E.** 2,3,4,5.

Indicate which of the following are classified as diseases with average risk of bacterial endocarditis:

- 1) acquired heart defects;
- 2) condition after coronary artery bypass grafting;
- 3) implantation of artificial heart valves;
- 4) hypertrophic cardiomyopathy;
- 5) ostium secundum atrial septal defect;
- 6) surgically created Blalock-Taussig shunt;
- 7) mitral valve prolapse without regurgitation;
- 8) medical history of bacterial endocarditis.

The correct answer is:

- **A.** 1,2,3,8.
- **B.** 2,5,7.
- **C.** 1,4.
- **D.** 3,6,8.
- **E.** 3,6,7,8.

## Pytanie nr 108

Which of the following circumstances **does not** justify leaving a fractured apex of the root?

- **A.** small size of the left fragment, no more than 4 to 5 mm.
- **B.** shallow location of the root, which allows for easy extraction in the case of complications.
- **C.** noninfectious tooth and no periapical changes on the radiological image.
- **D.** surgical extraction of the apex may cause damage to anatomical structures, mainly the inferior alveolar nerve.
- **E.** extraction attempt may cause the fragment to displace into tissues or the maxillary sinus.

## Pytanie nr 109

The anesthetic that can be used only in superficial anesthesia is:

B. ropivacaine.
C. prilocaine.
D. tetracaine.
E. benzocaine.
Pytanie nr <b>110</b>
Temporary disorders observed after surgical treatment of the glossopharyngeal nerve neuralgia include: 1) arrhythmia; 2) hearing impairment; 3) ataxia; 4) nystagmus; 5) dysphagia. The correct answer is:  A. 1,2.  B. 1,5.  C. 1,3,4.
<b>E.</b> 1,3,4,5.
Pytanie nr 111
Indicate the true statement describing Rogue-Denker operation:
<b>A.</b> it is performed in the case of small lesions of the maxillary sinus instead of Caldwell-Luc procedure.
<b>B.</b> it consists in removing the anterior and medial maxillary sinus wall along with the bony rim of the piriform aperture.
C. it is used in the case of a maxillary sinus mucocele.
<b>D.</b> it is a functional endoscopic surgery.
E. it is a maxillary sinus puncture.

A. procaine.

The complications in the course of acute bacterial osteomyelitis include:
1) systemic infection;
2) focal infection;
3) metastatic abscesses;
4) thrombophlebitis of the face and cavernous sinus thrombosis;
5) abscesses and phlegmons of soft tissues.
The correct answer is:
A. all the above.
<b>B.</b> 1,2,4.
<b>C.</b> 2,3,5.
<b>D.</b> 1,3,4,5.
<b>E.</b> 1,3,5.
Pytanie nr 113
Indicate the true statements regarding tooth removal:  1) surgical division of the periodontal ligament (syndesmotomy) is performed using the Bein straight elevator, periapical curette or dental pliers;  2) beaks of the forceps should firmly grasp the edges of alveolar bone, excluding the situation where there is an unilateral cavity of gingival third, which may cause a crown fracture. In such case there is a need for an elevator or surgical removal of the tooth;  3) oscillating movement, which is applied in buccoocclusal direction, is used for extracting upper premolars;  4) when removing the roots of teeth which transection resembles a circle (such as lower incisors, upper mesial incisor) it is sensible to use rotational or half-rotational motion. The correct answer is:
<b>A.</b> 1,2.
<b>B.</b> 1,3.
<b>C.</b> 1,4.
<b>D.</b> 2,3.
<b>E.</b> 2,4.
Pytanie nr <b>114</b>

. ytanie in ii

1) haemorrhagic disease or diathesis;
2) acute infectious diseases;
3) ulcerous inflammation of the oral mucosa;
4) uncontrolled diabetes;
5) teeth in irradiated tissues;
6) stage II trismus.
The correct answer is:
A. all the above.
<b>B.</b> 2,3,6.
<b>C.</b> 3,5,6.
<b>D.</b> 4,6.
<b>E</b> . 3,5.
Pytanie nr <b>115</b>
Indicate the true statement concerning fibrous dysplasia (FD):
<b>A.</b> FD is a disorder in which abnormal compact fibrous tissue with elements of chondral structures, ossifications and calcifications replaces normal cancellous bone.
B. most frequent FD variant is monostic.
C. coexistence of FD and soft tissue myxomas is called Mazabraud syndrome.
<b>D.</b> course of FD can be complicated by odontogenic inflammation, which can take the form of bone inflammation.
E. all the above.
Pytanie nr <b>116</b>
The characteristics of benign ameloblastoma that can suggest the risk of its malignant transformation <b>do not</b> include:
A. expansive clinical advancement of the primary tumour.
B. significant length of the disease.
C. repeat surgery to totally remove tumour remnants.
<b>D.</b> unilocular or extra-osseous ameloblastoma.

E. multiple (in terms of time or localization) recurrences.
Pytanie nr <b>117</b>
Which of the following radiological images <u>does not</u> resemble an odontogenic myxoma?
A. "frosted glass".
B. "snowstorm".
C. "tightrope".
<b>D.</b> "soap bubble".
E. "honeycomb".
Pytanie nr <b>118</b>
Indicate the correct sentences concerning the intra oral infraorbital nerve block:  1) place the index finger of the left hand on the inferior bony margin of the orbit in the line of the pupil, when the patient is asked to look straight forward;  2) before the insertion of the needle, disinfection of the mucosa is a must, regardless of the patient's oral hygiene;  3) needle is inserted in the fornix of the vestibule, around 0.5 cm from the gingival margin, just above the lateral incisor;  4) needle is advanced backwards, upwards and outwards, maintaining the contact with the bone;  5) there is no need for aspiration before depositing the anesthetic;  6) during the administration of anesthetic we ask the patient not to close his/her eyes. The correct answer is:
<b>A.</b> 1,3,4.
<b>B.</b> 1,2,3,4.
<b>C.</b> 1,2,4,5.
<b>D.</b> 1,3,4,6.
<b>E.</b> 1,3,4,5,6.

Indicate anatomical structures that pass through the parotid gland:

- 1) internal carotid artery;
- 2) internal jugular vein;

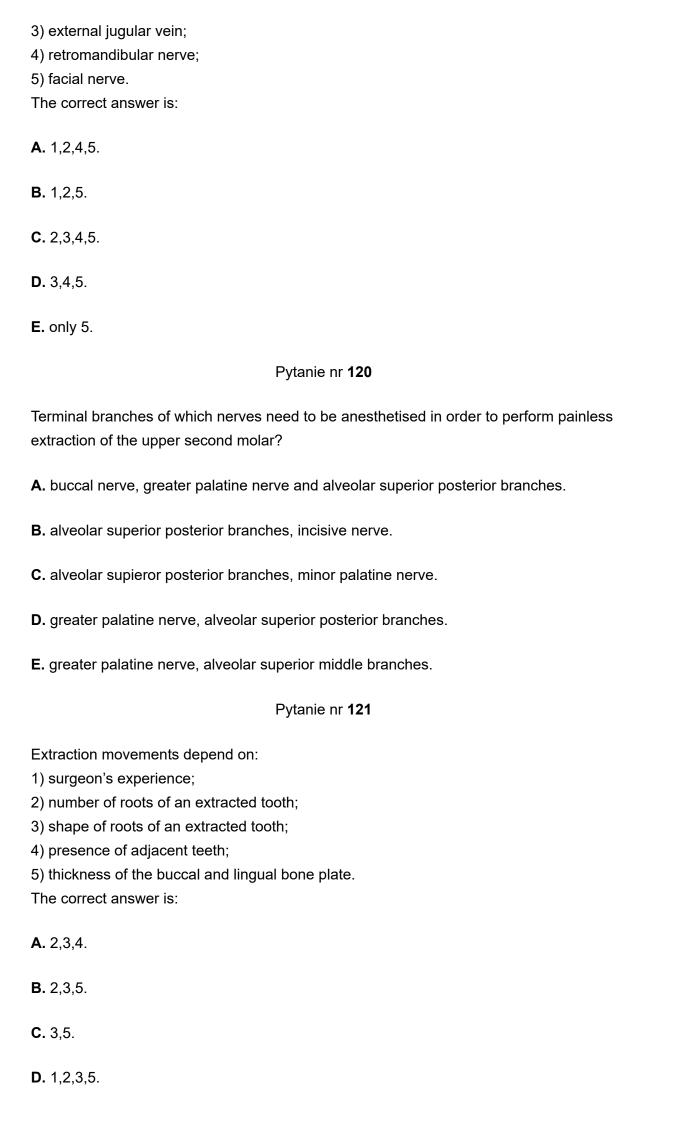

E. all the above.

### Pytanie nr 122

Indicate **the false** statement concerning the pharmacotherapy of stomatognathic system diseases:

- **A.** simultaneous administration of two NSAIDs is a common practice and leads to the synergistic effect and desired therapeutic result.
- **B.** administering two drugs, which action is aimed against anaerobic bacteria, such as a combination of clindamycin and metronidazole is considered a mistake.
- **C.** lowering the dosage or cessation of antibiotic treatment after the improvement of a clinical condition leads to the selection of resistant strains.
- **D.** combining a bactericidal drug with a bacteriostatic one is considered a mistake.
- **E.** administration of too low a dose of an antibiotic causes inability to obtain the minimum inhibitory concentration (MIC).

### Pytanie nr 123

Indicate <u>the false</u> statement concerning dental procedures in patients receiving oral anticoagulants (OACs):

- **A.** in patients subjected to invasive dental procedures of a small or medium bleeding risk, there is no need for stopping OACs therapy; the treatment can be performed with INR between 2.0 3.5, with its evaluation done on the day of the scheduled procedure or the day before.
- **B.** in patients qualified for massive invasive surgical procedures of a major bleeding risk which also pose a medium or high risk of thromboembolic events, the bridge therapy should be implemented.
- **C.** in patients qualified for massive invasive surgical procedures of major bleeding risk, OACs therapy can be discontinued if the patient belongs to the group of the low risk of thromboembolic events, in coordination with the treating physician: acenocoumarol should be discontinued for 5 days, and warfarin for 1 to 2 days before the planned surgery to decrease INR to less than 1,5.
- **D.** in the case of massive oral cavity sanitation in patients with a high bleeding risk, but belonging to the group of the low risk of thromboembolic events, the maximum safe OACs withdrawal period is 7 days.
- **E.** in the case of the necessity of a very fast anticoagulative drug action reversal, the

transfusion of fresh frozen plasma is used.

## Pytanie nr 124

1 ytanie ni 124
Which sentences on pterygopalatine space abscesses are true?  1) exophthalmos never shows as its manifestation;  2) the abscess can originate in the pterygomandibular space;  3) hematoma suppuration after an injury on injection to the pterygoid venal plexus can be their causative factor;  4) the abscess should never be incised externally;  5) may spread by continuity to the parapharyngeal space.  The correct answer is:
<b>A.</b> 3,5.
<b>B.</b> 2,3,5.
<b>C.</b> 1,4.
<b>D.</b> 2,4.
<b>E.</b> 2,3.
Pytanie nr <b>125</b>
In the course of which systemic disease does the enlargement of regional occipital and parotid lymph nodes occur?
A. AIDS.
B. rubella.
C. infectious mononucleosis.
D. odontogenic abscess.
E. uncomplicated parotid sialolithiasis.
Pytanie nr <b>126</b>
According to the presently hinding histological classification of the adoptogenic tumors

According to the presently binding histological classification of the odontogenic tumors by WHO, complex odontoma ranks among:

- 1) odontogenic benign tumors;
- 2) benign lesions connected to the bone;
- 3) odontogenic tumors containing the odontogenic epithelium with a mature fibrous tissue without ectomesenchyme;
- 4) odontogenic tumors containing odontogenic epithelium and odontogenic

$\   \textbf{5) odontogenic tumors containing mesenchyme and/or odontogenic ectomesenchyme,} \\$
which can contain odontogenic epithelium.
The correct answer is:
<b>A.</b> 1,4.
<b>B.</b> 1,5.
<b>C.</b> 2,3.
<b>D.</b> 2,4.
<b>E.</b> 2,5.
Pytanie nr <b>127</b>
The intracranial complications of chronic sinusitis include:
1) subperiosteal abscess;
2) cavernous sinus thrombosis;
3) brain abscess;
4) subdural empyema;
5) cerebral venous sinus thrombosis.
The correct answer is:
<b>A.</b> 1,2,3,4.
<b>B.</b> 1,2,3,5.
<b>C.</b> 1,2,4,5.
<b>D.</b> 2,3,4,5.
<b>E.</b> 2,3,4.
Pytanie nr 128
The most common type of fibrous dysplasia is the form of:
A. monoostic fibrous dysplasia.
B. polyostic fibrous dysplasia.

 $\textbf{C.} \ \text{cranio-facial fibrous dysplasia}.$ 

**D.** cranial fibrous dysplasia.

ectomesenchyme, which can create hard tissue structures;

**E.** none of the above. Pytanie nr 129 During an endodontic treatment, the patient experienced mandible dislocation, reposition of which was ineffective. The procedure should be retried after performing the anesthesia of: A. buccal nerve. **B.** inferior alveolar nerve. C. masticatory nerve. **D.** lingual nerve. **E.** posterior superior alveolar nerves. Pytanie nr 130 Indicate the true statements concerning phlegmon: 1) it is an acute, diffuse, purulent inflammation;

- 2) its borders are clearly palpable;
- 3) purulent exudate after abscess incision is a characteristic feature;
- 4) it involves more than one fascial space;
- 5) general condition of the patient is severe and hospitalization is required.

The correct answer is:

- **A.** 1,3,4,5.
- **B.** 1,4,5.
- **C.** 1,2,4,5.
- **D.** 1,3,5.
- **E.** all the above.

#### Pytanie nr 131

Indicate true statements concerning sanitation of the oral cavity:

- 1) sanitation of the oral cavity is a complex of treatment-and-prophylactic measures aimed at removing calculus, fractured teeth and filling carious cavities;
- 2) radical removal of all odontogenic inflammatory foci in patients with, or suspected of, focal diseases; it is known as absolute sanitation;
- 3) primary inflammatory focus is defined as a pathological inflammatory lesion, usually acute, which constitutes a source of bacterial, toxic, allergic or nervous influence,

causing focal symptoms and sustaining pathological changes in distant organs; 4) primary focal infections are periapical, such as radicular cysts or periapical granuloma;
5) antibiotic prophylaxis is essential for performing absolute sanitation.  The correct answer is:
A. all the above.
<b>B.</b> 1,2,3,5.
<b>C.</b> 2,3,4.
<b>D.</b> 1,2,5.
<b>E.</b> 3,4,5.
Pytanie nr 132
The risk of neoplastic transformation in the course of leukoplakia is assessed based on:
A. stage of epithelium's dysplasia, assessed microscopically.
B. extent of the lesion.
C. presence of inflammation.
D. patient's age.
E. none of the above.
Pytanie nr 133
According to the FDA, pharmaceuticals used in pregnant women are divided into 5 categories which correspond to their teratogenic risk to the fetus. Lidocaine is categorized as:
<b>A.</b> A.
<b>B.</b> B.
<b>C.</b> C.
<b>D.</b> D.
<b>E.</b> E.

peripheral ameloblastoma;
2) ameloblastic fibroma;
3) malignant ameloblastoma;
4) cementoblastoma;
5) peripheral secondary ameloblastic carcinoma.
The correct answer is:
<b>A.</b> 1,5.
<b>B.</b> 2,5.
<b>C.</b> 4,5.
<b>D.</b> 3,5.
<b>E.</b> 2,3.
Pytanie nr <b>135</b>
The early local complications of local anesthesia <b>do not</b> include:
A. pain and oedema.
B. anemisation of the facial skin.
C. nerve injury.
<b>D.</b> paresthesia of the facial nerve.
E. insufficient anesthetic effect.
Pytanie nr <b>136</b>
Peripheral paralysis of the facial nerve <u>is not</u> observed in the course of:
A. Melkersson-Rosenthal syndrome.
B. diabetes.
C. sarcoidosis.
<b>D.</b> active herpes virus infection.
E. Sjörgen syndrome.

The peripheral damage of the facial nerve can be manifested as:
1) Owinski sign;
2) Vincent sign;
3) auricular hyperesthesia;
4) lacrimation;
5) hypoesthesia of the buccal skin.
The correct answer is:
<b>A.</b> 3,4.
<b>B.</b> 1,5.
<b>C.</b> 2,5.
<b>D.</b> 1,2.
E. none of above.
Pytanie nr 138
Indicate <u>the false</u> statements concerning the aneurysmal and solitary bone cyst:  1) such lesions should not be referred to as "cysts", due to the fact that they do not have the epithelial lining;  2) in the ethiopathogenesis of solitary bone cyst, the role of septic necrosis of cancellous bone is emphasized;  3) aneurysmal cyst, similar to solitary bone cyst, is characterized by slow growth and occasional distension of the bone;  4) image of a solar afterglow is sometimes observed in an aneurysmal cyst, which is similar to sarcoma.  The correct answer is:
<b>A.</b> 1,2,3.
<b>B.</b> 1,2.
<b>C.</b> 1,4.
<b>D.</b> 2,4.
<b>E.</b> 2,3.
Pytanie nr 139
Indicate the features of complex odontoma:  1) it is the most common odontogenic tumour:

- 1) it is the most common odontogenic tumour;
- 2) in women it occurs twice as often as in men;
- 3) the most common location is the lateral part of the mandible body;

- 4) in rare cases it may erupt and then it is called an erupted odontoma;
- 5) it consists only of dentine, of chaotic structure;
- 6) the tumour is painless and slowly growing;
- 7) Reichart and Philipsen identified four stages of tumour development;
- 8) higher opacity of tumour tissues when comparing to surrounding teeth is a feature characteristic of late stages of tumour development;
- 9) lower opacity of tumour tissues when comparing to surrounding teeth is a feature characteristic of late stages of tumour development.

The correct answer is:



**B.** 2,5,7.

**C.** 3,6,8.

**D.** 4,7,8.

**E.** 2,3,6.

## Pytanie nr 140

According to the current theory the Stafne defect develops as a result of:

- **A.** presence of ectopic gland tissue around the angle and inferior border of the mandible body.
- **B.** increased blood pressure in the facial artery, which wraps the mandible body from below and causes its resorption.
- **C.** depression created by gland tissue of the excessively remodelled lobe of a big, usually submandibular, salivary gland.
- **D.** healed cavity caused by the solitary cyst or eosinophilic granuloma.
- **E.** deformation of the mandibular bone in the course of growth.

#### Pytanie nr 141

Indicate the true statements concerning surgical procedures in patients with the history of recent radiation therapy:

- 1) post-extraction wound should be tightly sutured, but without excessive tissue stress;
- 2) wide spectrum antibiotic should be administered prophylactically before the surgery, without the need for continuity;
- 3) local anesthetic with vasoconstrictors should be used;
- 4) the wound should be tightly closed, therefore incising and performing the periosteal flap is indicated in order to mobilize the tissues;

b) alveoplasty at the post-extraction site should be considered in order to smooth out
the bony edges.
The correct answer is:
<b>A.</b> 1,4.
D 45
<b>B.</b> 1,5.
C 24
<b>C.</b> 2,4.
<b>D.</b> 3,5.
<b>D.</b> 5,5.
<b>E.</b> 4,5.
<b>L.</b> 4,0.
Pytanie nr <b>142</b>
, and the second
Which of the following bone/bone substitute materials used in bone augmentation can
trigger osteoinduction (osteostymulation)?
A. alloplastic materials.
B. autogenic and allogenic materials.
C. alloplastic and autogenic materials.
<b>D.</b> only autogenic materials.
E. alloplastic, autogenic and xenogenic materials.
Pytanie nr <b>143</b>
Indicate the proper sequence of the following stages of tooth extraction:
1) alveolar process grip;
2) disruption of the periodontal ligament;
3) applying the forceps;
4) inserting the beaks and closing the forceps;
5) luxation of tooth;
6) removing the tooth from the alveolus;
7) monitoring of the alveolus;
8) adequate dressing of the alveolus.
The correct answer is:
<b>A.</b> 1,2,3,4,5,6,7,8.
<b>B.</b> 1,2,3,4,5,6,8,7.
<b>C.</b> 1,2,5,4,6,7,8.

<b>E.</b> 2,1,3,4,5,6,7,8.
Pytanie nr <b>144</b>
Which of the following incisions should be applied when performing a resection together with decompression of the cyst?
A. Partsch incision.
B. Pichler incision.
C. horizontal incision.
D. angular incision.
E. any of the above.
Pytanie nr <b>145</b>
Multifocal occurrence of odontomas can be associated with the following syndrome:
A. Noonan.
B. Klippel-Feil.
C. Reye.
<b>D.</b> Gardner.
E. Crouzon.
Pytanie nr <b>146</b>
Conditions classified as diseases with a high risk of bacterial endocarditis include:  1) implantation of artificial heart valves;  2) acquired heart defects;  3) ostium secundum atrial septal defect;  4) medical history of bacterial endocarditis;  5) congenital heart defects;  6) hypertrophic cardiomyopathy;  7) the condition post coronary artery bypass surgery.
The correct answer is:

**D.** 2,1,3,4,5,6,8,7.

**A.** 1,2,3.

<b>B.</b> 1,4,5.
<b>C.</b> 3,5,7.
<b>D.</b> 5,6,7.
<b>E.</b> 3,4.
Pytanie nr <b>147</b>
Indicate true sentences concerning the suppurative inflammation of the socket (alveolitis purulenta):  1) it is a confined bone inflammation;  2) local causes of the inflammation are: granular tissue left in the alveolus, calculus, part of the root, traumatization of the alveolus during the extraction;  3) surrounding of the alveolus is not inflammated;  4) it causes severe pain;  5) it can cause the inflammation of lymph nodes.  The correct answer is:  A. 1,3,5.
<b>B.</b> 1,2,4.
<b>C.</b> 2,3,4.
<b>D.</b> 1,2,3,5.
<b>E.</b> 1,2,4,5.
Pytanie nr 148
Gummas developing in late and congenital syphilis are usually located in the area of:
A. soft palate and eyeballs.
B. soft palate and cheeks.
C. hard palate and the nasal septum.
<b>D.</b> pharynx and tonsils.
E. cheeks and the tongue.

Indicate the true statements concerning adenoid cystic carcinoma:
1) its another name is cylindroma;
2) it usually develops in small salivary glands of the oral cavity and palate;
3) it usually develops in large salivary glands of the oral cavity and palate;
4) it grows fast;
5) it grows slowly;
6) it never spreads through perineural space;
7) it infiltrates soft tissues and bones.
The correct answer is:
<b>A.</b> 2,4,7.
<b>B.</b> 2,5,7.
<b>C.</b> 1,4,7.
<b>D.</b> 3,5,6.
<b>E.</b> 1,2,5,7.
Pytanie nr <b>150</b>
Which anaesthetic <b>should not be used</b> in patients with cardiologic history, who require administration of drugs that decrease the heart rate?
A. lidocaine.
B. articaine.
C. bupivacaine.
D. mepivacaine.
E. ropivacaine.
Pytanie nr <b>151</b>
Choose the true statements regarding cementoblastoma:  1) it derives from ectomesenchymal periodontal cells;  2) it derives from cementoblasts;  3) its peak of incidence falls in the 1st decade of life;  4) it can develop in contact with deciduous teeth;  5) its radiological image resembles soap bubbles.  The correct answer is:

**A.** 1,2,4.

Indicate the true sentence concerning the chlorhexidine:

- 1) it is widely used in the prophylaxis and treatment of oral cavity mucosa infections;
- 2) high effectiveness and very low toxicity contribute to its popularity;
- 3) its characteristic property is significant adhesion to the skin and oral mucosa;
- 4) chlorhexidine is effective against Gram-negative bacteria and all viruses and fungi;
- 5) it has a barely noticeable effect against Gram-positive bacteria, and against some it has no effect at all;
- 6) it affects bacterial spores.

The correct answer is:

- **A.** 1,2,3.
- **B.** 1,5,6.
- **C.** 1,2,6.
- **D.** 4,5,6.
- **E.** 2,3,5.

## Pytanie nr 155

A 45-year-old patient came in with reoccurring pain and swelling in the central maxillary incisors. Clinical examination revealed: the teeth painful on vertical percussion, slight pain in the 11 and 12 vestibule region. A prosthetic crown on the tooth 12 and a big filling in the tooth 11. Edema at the palatine side of the involved region. No pathological movement of the involved teeth. No constitutional symptoms. The X-ray of the 11 and 12 region is showed below. What is your diagnosis and treatment?

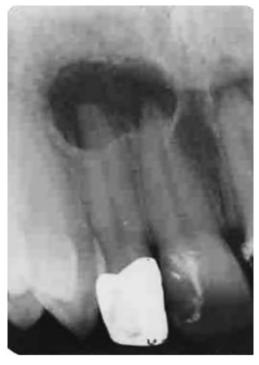

A. diagnosis - acute purulent periapical inflammation with periapical granuloma;

treatment - on the day of admission drainage of the abscess, opening of the involved teeth, antibiotic administration depending on patient's medical history and a follow up the next day.
<b>B.</b> diagnosis - purulent inflammation of the odontogenic cyst; treatment - on the day of admission drainage of the abscess, opening of the involved teeth, antibiotic administration depending on patient's medical history and a follow up the next day.
C. diagnosis - odontogenic cyst; treatment - on the day of admission resection of the roots of the involved teeth with antibiotic prophylaxis, a follow up the next day.
<b>D.</b> diagnosis - acute purulent inflammation of the periapical tissues with periapical granuloma.
treatment - on the day of admission drainage of the abscess, opening of the involved teeth, antibiotic therapy and a follow up the next day.
<b>E.</b> diagnosis - purulent inflammation of the odontogenic cyst. treatment - on the day of admission enucleation of the cyst. A follow up in 7 days.
Pytanie nr <b>156</b>
Pantomography <u>does not</u> provide pictures that are:
Pantomography <u>does not</u> provide pictures that are: <b>A.</b> intraoral.
A. intraoral.
A. intraoral.  B. layered.
A. intraoral.  B. layered.  C. overviews.
<ul><li>A. intraoral.</li><li>B. layered.</li><li>C. overviews.</li><li>D. enlarged.</li></ul>
<ul> <li>A. intraoral.</li> <li>B. layered.</li> <li>C. overviews.</li> <li>D. enlarged.</li> <li>E. posterior-anterior.</li> </ul>
A. intraoral.  B. layered.  C. overviews.  D. enlarged.  E. posterior-anterior.  Pytanie nr 157

**C.** incision of the abscess and its drainage.

**D.** administration of antibiotics, incision of the abscess and its drainage.

**E.** none of the above.

### Pytanie nr 158

The Stafne bone defect is:

**A.** usually unilateral bone defect occurring always in the lateral part of the mandible body on the lingual side, caused by a pressure from the remodelled submandibular gland.

**B.** always unilateral bone defect occurring usually in the lateral part of the mandible body (80-90%), rarely in the mental part (10-20%), on the lingual side, caused by a pressure from the remodelled submandibular gland.

**C.** usually unilateral bone defect occurring most often in the lateral part of the mandible body (80-90%), rarely in the mental part (10-20%), on the lingual side, caused by a pressure from the remodelled submandibular gland.

**D.** always unilateral bone defect occurring usually in the lateral part of the mandible body (80-90%) on the lingual side caused by a pressure from the remodelled submandibular gland, rarely in the mental part (10-20%) caused by a pressure from the remodelled sublingual gland.

**E.** usually unilateral bone defect occurring most often in the lateral part of the mandible body (80-90%) on the lingual side caused by a pressure from the remodelled submandibular gland, rarely in the mental part (10-20%) caused by the pressure from the remodelled sublingual gland.

## Pytanie nr 159

Which of the following are used during the hematological preparation of a patient with haemophilia B for an essential surgery?

- 1) factor VIII concentrate;
- 2) prothrombin complex concentrate;
- 3) purified fibrinogen;
- 4) optionally fresh frozen plasma;
- 5) factor IX concentrate.

The correct answer is:

- **A.** 2,4,5.
- **B.** 1,2,4.
- **C.** 3,4,5.
- **D.** 1,4,5.

E. congenital syphilis.

## Pytanie nr 160

The primary odontogenic lesion is:
A. uncomplicated pulp necrosis.
B. radicular cyst.
C. periapical lesion.
<b>D.</b> difficult tooth eruption.
E. osteitis.
Pytanie nr <b>161</b>
The point of needle insertion in the case of a masseteric nerve block (Bercher's technique) is:
<b>A.</b> crossing of two lines - horizontal, running 1cm under and parallel to the zygomatic arch, and vertical running just 1cm anterior to the head of the mandible.
<b>B.</b> angle created by the anterior margin of the masseter muscle and the lower rim of the zygomatic arch.
<b>C.</b> 0.5 cm below the masticatory surface of the upper third molar, perpendicularly to the surface of the mucosa (with the mouth wide open).
<b>D.</b> point just below the earlobe beyond the mandibular ramus.
E. none of the above.
Pytanie nr <b>162</b>
"Cold abscess" is a characteristic feature of:
A. ulcerous tuberculosis.
B. colliquative tuberculosis.
C. tuberculosis luposa.
D. acquired syphilis.

Pytanie nr 163
The disadvantages of two-step treatment of jaw cysts include:  1) length of the treatment;  2) necessity for performing two surgeries;  3) correct position of teeth in the arch, avoiding the occlusal disorders;  4) discomfort caused by a necessity of using the obturator and compliance with hygiene rules;  5) possibility of performing both steps in local anaesthesia, without the necessity for hospitalizing the patient;  6) two relatively simple stages of the surgical treatment can easily be performed in medically compromised patients, and also in children and adolescent.  The correct answer is:
<b>A.</b> 1,2,4.
<b>B.</b> 2,3,4.
<b>C.</b> 3,4,5.
<b>D.</b> 3,5,6.
<b>E.</b> 2,5,6.
Pytanie nr <b>164</b>
The EMLA cream:
A. is a product containing lidocaine and procaine.
<b>B.</b> should not be applied on the mucosa.
C. should not be applied on damaged skin.
<b>D.</b> true answers are A and C.
E. true answers are A, B and C.
Pytanie nr <b>165</b>

The complications of bacterial chronic bone inflammation include:

soft tissue abscess;
 renal amyloidosis;
 TMJ ankylosis;

5) malignant transformation into a sarcoma;

6) relapse after nonradical excision of the lesion.

4) sepsis;

<b>D.</b> 2,3,5,6.
E. 1,2,5,6.
Pytanie nr <b>166</b>
The treatment of infiltrative actinomycosis includes:  1) incision and drainage of the abscesses;  2) antibiotic therapy;  3) physiotherapy;  4) removing all potential odontogenic infections;  5) vitamin B and C supplementation.  The correct answer is:
<b>A.</b> 1,2.
<b>3.</b> 1,2,3.
<b>C.</b> 2,3,4.
<b>D.</b> 2,3,4,5.
E. all of the above.
Pytanie nr <b>167</b>
ndicate the <u>false</u> information regarding actinomycotic inflitration:
<b>A.</b> it is usually localized in the preauricular and submandibular area.
<b>3.</b> it is usually very painful on palpation.
C. the skin covering the infiltration is usually reddened.
<b>D.</b> it can be accompanied by fistulas, especially in lengthy cases.
it is usually not accompanied by a reaction from surrounding lymph nodes

The correct answer is:

**A.** 1,2,3,5.

**B.** 1,3,5,6.

**C.** 2,3,4,6.

indicate the true statements concerning composite odontonia (OCp).
1) it is the most common odontogenic tumor;
2) common location of an OCp between the root of the deciduous tooth and the crown
of the germ, is the cause of the impaction of the latter;
3) odontoids are small, residual "teeth", which constitute the non-encapsulated lesion of
OCp;
4) treatment of choice is the enucleation of the tumor with subsequent extraction of the
impacted tooth;
5) OCp does not show sex predilection and in 75% of cases is discovered before 20
years of age.
The correct answer is:
<b>A.</b> 1,2,3.
<b>B.</b> 1,4,5.
C 245
<b>C.</b> 2,4,5.
<b>D.</b> 2,5.
<b>E.</b> 2,4.
Pytanie nr <b>169</b>
A radiologic image of multilocular ameloblastoma is not always unambiguous and often
depends on the location and the stage of neoplasm. Indicate the terms used to describe
this radiologic image:
1) honeycomb;
2) soap bubbles appearance;
3) champagne bubbles appearance;
4) spotted eyes appearance;
5) solar afterglow appearance.
The correct answer is:
<b>A.</b> 1,2,3.
<b>B.</b> 3,4,5.
<b>C.</b> 2,5.
<b>D.</b> 1,2,4.
<b>E.</b> 3,5.
,
Pytanie nr <b>170</b>

Indicate the true statement concerning socket sealing:

1) it is one of the techniques of preserving the volume of alveolar process bone and beneficial architecture of soft tissues; 2) it consists in applying bone substitute material to the alveolus and securing it with a membrane; 3) it consists in covering the alveolus with a membrane, collagen or autogenous soft tissue transplant without previously filling it; 4) it leads to the preservation of the correct vestibular and dorsal contour of soft tissues; 5) it is associated with applying the bone graft or bone substitute material to the postextraction socket, surrounded by completely preserved bone walls. The correct answer is: **A.** 1,2,3. **B.** 1,3,5. **C.** 1,3,4. **D.** 2,3,5. **E.** 2,4,5. Pytanie nr 171 The surgical and orthopedic methods of mandibular fracture treatment, which are directed toward maximal rehabilitation of the mandible **do not** include: A. Adams fixation. **B.** wire osteosynthesis. **C.** miniplate osteosynthesis. **D.** transosseous fixation. **E.** all the above are included. Pytanie nr 172 Treatment methods of the radicular cyst include:

# 4) two stage treatment;

5) Denker method surgery.

1) endodontic treatment of the causal tooth;

2) enucleation of the cyst along with the extraction of causal tooth/teeth;

3) enucleation of the cyst along with the apical resection of causal tooth/teeth;

The correct answer is:

**A.** only 1.

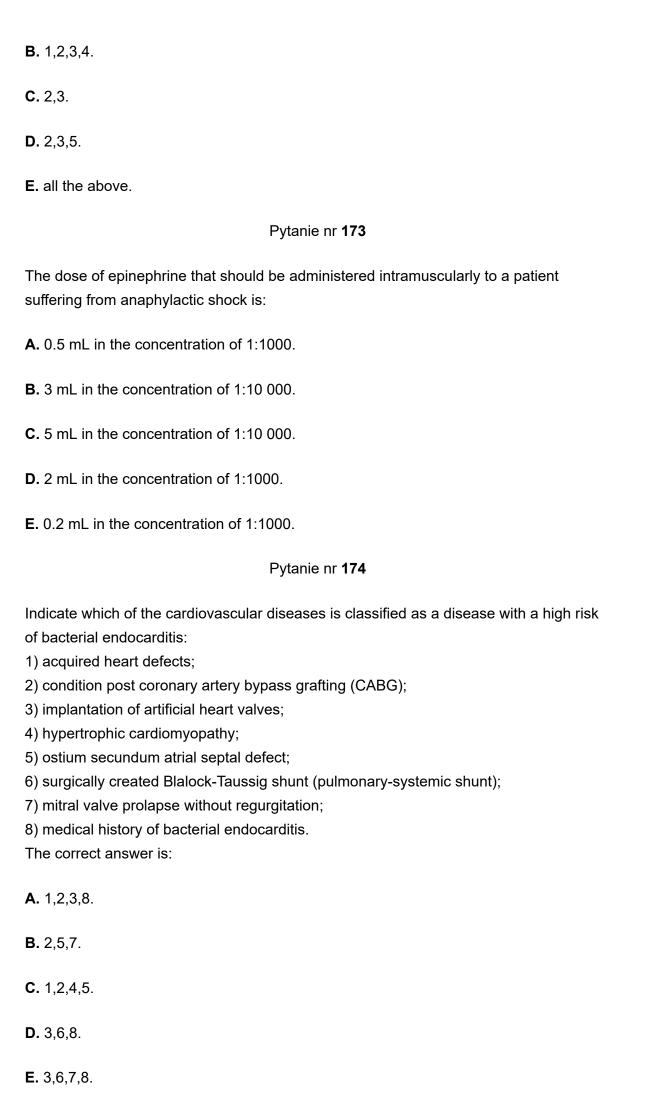

Indicate the true statements concerning maxillary and mandibular actinomycosis:  1) it is caused by Actinomyces species;  2) it usually develops in the maxilla, especially in the area of the zygomatic process 3) peripheral actinomycosis spreads from the mucosa and skin;  4) suppurative and lumpy forms, apart from pharmacological, require also surgical treatment;  5) granulomatous tissue excavated from the fistula can serve as a material for histopathologic examination.  The correct answer is:
<b>A.</b> 1,2,4.
<b>B.</b> 3,5.
<b>C.</b> 1,3,4,5.
<b>D.</b> 1,3,5.
E. all the above.
Pytanie nr <b>176</b>
Indicate complications that may be observed in the course of acute osteomyelitis:  1) sepsis; 2) metastatic abscesses to the brain; 3) facial thrombophlebitis; 4) amyloidosis of the parenchymal organs; 5) disorders of growth and distortions of the facial bones in children. The correct answer is:
<b>A.</b> 1,4,5.
<b>B.</b> 3,4.
<b>C.</b> 1,2,3.
<b>D.</b> 1,2,5.
E. all the above.

Pytanie nr 177

The two-step surgery  $\underline{\text{is not}}$  performed in the case of:

B. follicular cyst.
C. nasopalatine duct cyst.
D. mucous retention cyst.
E. odontogenic keratocyst.
Pytanie nr 178
Non-cancerous bone lesions in the group of tumors and other lesions associated with the bone include:  1) florid dysplasia; 2) cementoma; 3) central giant-cell granuloma; 4) ameloblastic fibroma; 5) aneurysmal cyst. The correct answer is:
<b>A.</b> 1,2.
<b>B.</b> 2,3,5.
<b>C.</b> 1,4.
<b>D.</b> 1,3,5.
<b>E.</b> 2,3,4.
Pytanie nr <b>179</b>
Unilocular ameloblastoma sometimes might be treated conservatively, without radically resecting the bone. Such possibility <b>does not</b> concern cases of unilocular ameloblastoma:  1) developing in children; 2) developing in the lateral part of the mandible; 3) developing in the lateral part of the maxilla; 4) with a microscopically confirmed intramural growth type; 5) with a microscopically confirmed intraluminal growth type. The correct answer is:
<b>A.</b> 1,4,5.

**A.** radicular cyst.

**B.** 2,4.

<b>C.</b> 3,4.
<b>D.</b> 1,3,5.
<b>E.</b> 3,5.
Pytanie nr <b>180</b>
Which of the following drugs are not contraindicated during pregnancy?  1) lidocaine; 2) mepivacaine; 3) tetracycyline; 4) cephalosporin; 5) bupivacaine; 6) amoxycyline; 7) clindamycin. The correct answer is:
<b>A.</b> 1,4,6,7.
<b>B.</b> 1,2,4,6,7.
<b>C.</b> 1,6.
<b>D.</b> 2,3,5.
E. only 3.
Pytanie nr <b>181</b>
P-ASA block injection:  1) can be used before the extraction of the first upper premolar;  2) is a single-site injection to the incisive canal;  3) allows for anesthetizing a large area with a high dose of anesthetic from a single injection;  4) allows for anesthesia from the first incisor to the mesial roots of the first molar;  5) does not cause collateral upper lip anesthesia.  The correct answer is:
<b>A.</b> 1,4.
<b>B.</b> 2,5.
<b>C.</b> 2,3,5.
<b>D.</b> 1.2.3.4.

The most common cyst of the jaws is:
A. radicular cyst.
B. dentigerous cyst.
C. gingival cyst.
<b>D.</b> eruption cyst.
E. incisive canal cyst.
Pytanie nr <b>183</b>
In the course of which abscesses listed below there is a risk of airway obstruction:  1) submasseteric;  2) subpalatal;  3) sublingual;  4) root of the tongue;  5) submental.  The correct answer is:  A. 1,4,5.  B. 2,3,4.  C. 3,4.  D. 1,2,3,4.  E. 1,3,4,5.
Pytanie nr <b>184</b>
Indicate the features which differentiate central facial nerve palsy from the peripheral one:  1) retained activity of the lower branch of the facial nerve;  2) unilateral paralysis of all the facial muscles;  3) maintained activity of the upper facial nerve branch;

5) all the facial muscles relaxation with preserved possibility to wrinkle forehead on the

The correct answer is:

affected side.

4) taste disturbances in the 2/3 anterior of the tongue;

<b>A.</b> 1,4.
<b>B.</b> 2,4.
<b>C.</b> 2,4,5.
<b>D.</b> 3,4.
<b>E.</b> 3,5.
Pytanie nr 185
In order to remove the tooth you need to break dental fibers and overcome the resistance of osseous tissue of the arch. This can be achieved by performing adequate movements for certain tooth group extraction. Which of the following movements is indicated for the extraction of maxillary 3rd molars?
A. swinging.
B. balancing and rotating.
C. half-turn.
<b>D.</b> balancing backward or outward.
E. balancing towards the palate.
Pytanie nr 186
Which of the following complications could occur during tooth extraction?
A. trismus.
B. episode of paroxysmal tachycardia.
C. Horner's syndrome.
<b>D.</b> necrosis of the mucosa.
E. none of the above.
Pytanie nr <b>187</b>
Heerfordt syndrome develops in the course of:

**A.** inflammation.

C. genetic disorder.
D. allergy.
E. long-term overload.
Pytanie nr 188
Indicate the correct scheme of trigeminal nerve neuralgia treatment:
A. analgesics->neurotomy->trigeminal nerve decompression.
<b>B.</b> anti-seizure drugs->neurotomy->trigeminal nerve decompression.
C. anti-seizure drugs-> 1 - 2% lidocaine nerve block -> exeresis.
<b>D.</b> anti-seizure drugs-> 1 - 2% lidocaine nerve block -> trigeminal nerve decompression.
E. analgesics->alcohol nerve block->exeresis.
Pytanie nr 189
Cirrhosis of the salivary gland may be a complication of sialolithiasis. Such diagnosis is an indication for:
A. administration of cholinergic drugs.
<b>B.</b> performing the histopathologic examination of a salivary gland sample.
C. excision of the salivary gland.
<b>D.</b> recommending a sialagogue diet.
E. administration of sympathomimetics.
Pytanie nr <b>190</b>
The <b>contraindication</b> to miniplate osteosynthesis for mandibular fractures is:
A. single fracture of the body of the mandible.
B. perimandibular abscess.
C. early fracture in patients with full dentition.
D true answers are A and B

**B.** trauma.

**E.** true answers are A, B and C.

**B.** luminal.

Pytanie nr <b>191</b>
The group of granulomatous diseases includes:  1) Wegener's granulomatosis;  2) Crohn's disease;  3) granulomatous cheilitis;  4) sarcoidosis;  5) Melkersson-Rosenthal syndrome.  The correct answer is:
<b>A.</b> 1,3.
<b>B.</b> 1,2,3,4.
<b>C.</b> 1,4,5.
<b>D.</b> all the above.
E. none of the above.
Pytanie nr <b>192</b>
Indicate the true statement concerning the radicular cyst (RC) and inflammatory paradental cyst (IPC):
A. both cysts are connected with the root canal.
<b>B.</b> only development of IPC is related to the inflammation process, RC develops regardless of the inflammation.
C. RC is more common in the maxilla, whereas IPC in the mandible.
<b>D.</b> both RC and IPC do not concern the deciduous teeth.
E. in both cysts pulp necrosis takes place.
Pytanie nr <b>193</b>
Which type of unicystic amelobastoma shows the highest local aggressiveness and a tendency to relapse?
A. mural.

C. Intraluminal.
D. polycystic.
E. desmoplastic.
Pytanie nr <b>194</b>
While performing an incision of a submandibular abscess, the surgeon needs to consider the location of:
A. sublingual nerve.
B. Stensen's duct.
C. Wharton's duct.
<b>D.</b> marginal mandibular branch of the facial nerve.
E. lingual artery.
Pytanie nr <b>195</b>
Acute suppurative osteomyelitis shows radiographic changes only after:
A. 2 days.
<b>B.</b> 2-4 days.
C. 5 days.
<b>D.</b> 7-10 days.
<b>E.</b> 10-14 days.
Pytanie nr <b>196</b>
A feature of inflammatory infiltration <u>is not</u> :
A. short period of development (counted in hours).
B. increased density.
C. increased temperature.
<b>D.</b> fluctuation.

E. redness. Alloplastic materials used in the augmentation of bone defects include: **A.** autogenous bone blocks or chips.

**C.** 1,2,3.

# Pytanie nr 197

<b>B.</b> material obtained from other species, such as Bio-Oss.
C. natural HA hydroxyapatite (from coral).
<b>D.</b> material obtained from an individual of the same species.
E. none of the above.
Pytanie nr 198
Temporary vegetative vascular disorders, abnormal heart rhythm, sudden changes in blood pressure and temporary swallowing disorders may occur after:
A. trigeminal nerve decompression.
B. Kraszewski's surgery.
C. surgical treatment of neuralgia of glossopharyngeal nerve.
D. Estlander's reconstruction.
E. selective parotidectomy.
Pytanie nr 199
In the atraumatic extraction technique:  1) biomechanical forceps can be used;  2) separation of the roots of multirooted teeth is performed;  3) excochleation of the alveolus is performed only in the case when the rtg shows a periapical granuloma;  4) bringing closer together the walls of the alveolus is performed in order to avoid rinsing the clot.  The correct answer is:
<b>A.</b> 1,2.
<b>B.</b> 2,4.

1) unilateral bloody discharge from the nose;
2) gomphiasis of the upper teeth;
<ul><li>3) Vincent's symptom;</li><li>4) lacrimation;</li></ul>
5) exophthalmos;
6) pain and tingling sensation in the cheek.
The correct answer is:
<b>A.</b> 1,2.
<b>B.</b> 1,2,6.
<b>C.</b> 4,5,6.
<b>D.</b> 1,2,4,5,6.
E. all the above.
Pytanie nr <b>201</b>
The characteristic feature of allogenic materials is:
A. absence of an immunological barrier.
<b>B.</b> osteogenic nature, with a simultaneous lack of osteoinductivity.
C. possible origin from alive and deceased patients.
<b>D.</b> true answers are A and B.
E. true answers are B and C.
Pytanie nr 202
Indicate the true statements concerning the mucocele:  1) it is usually located on the upper lip;  2) it develops in patients with poorly adjusted orthodontic appliances;  3) treatment of choice is the resection of the cyst along with surrounding salivary glands;

**D.** 1,2,4.

**E.** all the above.

The clinical symptoms of maxillary cancer include:

4) recurrence of mucocele in the case of micro-marsupialization is less frequent than in
the case of its resection;
5) in the case of multiple occurrence it is recommended to treat the mucocele with
carbon dioxide laser.
The correct answer is:
<b>A.</b> 1,2.
<b>B.</b> 1,2,3.
<b>C.</b> 2,3,5.
<b>D.</b> all the above.
<b>E.</b> 2,4.
Pytanie nr 203
On the interior side of the mandible <u>there is no</u> :
1) mylohyoid line;
2) oblique line;
3) inferior mental spines;
4) pterygoid tuberosity;
5) lingula of mandible;
6) mental tuberosity.
The correct answer is:
<b>A.</b> 1,2.
<b>B.</b> 2,3.
<b>C.</b> 2,6.
<b>D.</b> 3,6.
<b>E.</b> 4,5.
Pytanie nr <b>204</b>
The hematologic guidelines for preparing a patient with haemophilia A for surgery
include the transfusion of:
1) VIII factor concentrate;
2) IX factor concentrate;
3) cryoprecipitate;

4) fresh frozen plasma;5) purified fibrinogen.The correct answer is:

<b>A.</b> 1,3,4.
<b>B.</b> 2,3,4.
<b>C.</b> 4,5.
<b>D.</b> 2,5.
<b>E.</b> 1,3,5.
Pytanie nr <b>205</b>
Indicate the true statements concerning the treatment of the pterygomandibular abscess:
1) abscess is always incised extraorally;
2) incision should be always preceded by fine needle aspiration;
3) extraoral incision should be performed below the zygomatic arch;
4) in the case of intubation it should be performed intranasally;
5) in the case of an odontogenic cause, the treatment should be initiated with the
extraction of a causal tooth.
The correct answer is:
<b>A.</b> 1,3.
<b>B.</b> 1,2,5.
<b>C.</b> 1,3,4.
<b>D.</b> 2,4.
<b>E.</b> 2,4,5.
Pytanie nr 206
Trismus does not occur in the course of:
A. osteoradionecrosis of the mandible.
<b>B.</b> tumor of the parapharyngeal space.
C. difficult eruption of a lower third molar.
D. tetanus.
E. Costen's syndrome.

A local anesthesia is performed in a 5-year-old child (weighing 20 kg) with 2% lidocaine without vasoconstrictors. What is the maximal volume of the anesthetic solution, that can be given to this patient?

<b>A.</b> 10 mL.
<b>B.</b> 7 mL.
<b>C.</b> 5 mL.
<b>D.</b> 3 mL.
E. 1 mL.
Pytanie nr <b>208</b>
Which of the following is a malignant odontogenic tumor?
A. odontogenic clear cell carcinoma.
B. trabecular juvenile ossifying fibroma.
C. dentinogenic ghost cell tumor.
D. ameloblastic fibro-odontoma.
E. keratocystic odontogenic tumor.
Pytanie nr <b>209</b>
Which of the following statements concerning submasseteric abscess are true?  1) difficult lower third molar eruption should be included in the etiology;  2) crepitation is usually an accompanying symptom;  3) post traumatic hematoma suppuration may be a causative factor;  4) it is not accompanied by trismus;  5) treatment of choice is abscess incision and drainage.  The correct answer is:
<b>A.</b> 1,2,3.
<b>B.</b> 3,4.
<b>C.</b> 1,3,5.

**D.** 1,2,5.

Minor shiny blue-white nodules located on the palatal arches, lingual (little tongue) and along the palatine raphe, occur in:
A. sialometaplasia.
B. chlamydiosis.
C. sarcoidosis.
D. histiocytosis X.
E. Ludwig's angina.
Pytanie nr <b>211</b>
Indicate the false statements concerning the perimandibular abscess:  1) it can be caused by a difficult eruption of the lower third molar;  2) the treatment consists in an incision of the mucosa between the sublingual fold and alveolar part of the mandible;  3) it can be a complication of the submandibular salivary gland abscess;  4) it can be a complication of posttraumatic inflammation of the mandibular bone.  The correct answer is:
<b>A.</b> only 1.
<b>B.</b> only 2.
<b>C.</b> 2,3.
<b>D.</b> 2,4.
E. all the above.
Pytanie nr <b>212</b>

Indicate the true statements describing the submental abscess:

- 1) it is an extraoral abscess;
- 2) it results from inflammation in the area of lower premolars;
- 3) intraorally we observe oedema, redness and lifting of the oral cavity floor and sublingual folds;
- 4) the tongue is usually motionless and impeded swallowing and breathing can be observed;

The correct answer is:
<b>A.</b> 1,3,5.
<b>B.</b> 3,4,5.
<b>C.</b> 1,2,4.
<b>D.</b> 1,3,4,5.
E. all the above.
Pytanie nr 213
What amount of amoxicillin suspension (500 mg/5 ml) should be administered to an 8-year-old child weighing 25 kg before the extraction of tooth 46, if the child belongs to the risk group of infectious endocarditis:
<b>A.</b> 2 mL.
<b>B.</b> 5 mL.
<b>C.</b> 10 mL.
<b>D.</b> 12.5 mL.
<b>E.</b> 20 mL.
Pytanie nr <b>214</b>
Indicate the true statements concerning the treatment of the intraoral abscess:  1) in healthy patients it is mainly local; 2) in the case of a multiradicular tooth it requires performing Trauner procedure with simultaneous pulp chamber opening; 3) it always requires the incision of the abscess, regardless of the implemented treatment;
4) waiving the extraction during the first appointment is possible when the tooth requires
surgical removal; 5) it requires using antibiotics in any case as supportive treatment; 6) in the abscess of the canine fossa or the root of the tongue, the patient requires hospitalization. The correct answer is:

5) the abscess can spread to sublingual and submandibular space.

**B.** 1,4,6.

**A.** 1,6.

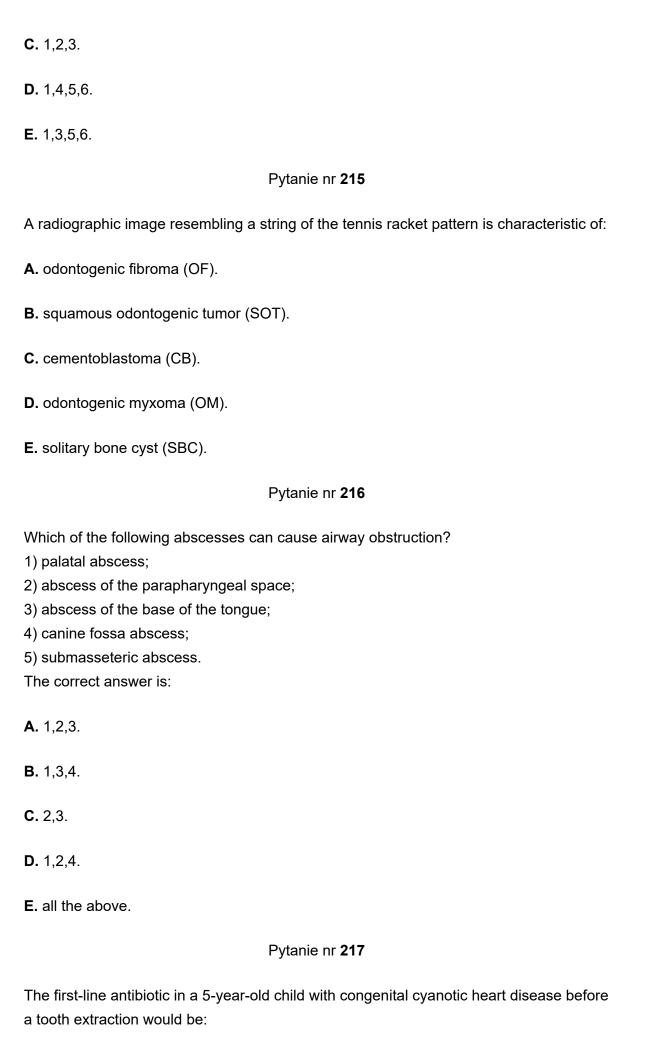

**A.** 50 mg/kg b.w. of amoxicillin.

B. 20 mg/kg b.w. of clindamycin. **C.** 50 mg/kg b.w. of cephalexin. **D.** 50 mg/kg b.w. of cefazolin. **E.** 20 mg/kg b.w. of azithromycin. Pytanie nr 218 Indicate the **false** statement regarding tooth reimpaction: A. it is a phenomenon of completely erupted tooth suffering from submergence into the alveolar bone. **B.** it is more often observed in deciduous than permanent teeth. C. in case of deciduous teeth, the reimpaction more often concerns second molars with accompanying absence or significant displacement of the permanent tooth germ. **D.** in reimpacted permanent upper molars root dilacerations are observed. **E.** one of the complications after an extraction of the reimpacted first lower permanent molar can be mandibular fracture. Pytanie nr 219 Lymph nodes hard on palpation, bundled into packets, subject to softening and forming painless areas of fluctuation with fistulas, are typical of: A. subacute type of lymph nodes tuberculosis. B. cancer metastasis. **C.** lymph node reaction to actinomycosis. **D.** acute suppurative nonspecific lymphadenitis. **E.** acute tuberculosis of lymph nodes. Pytanie nr 220 In the case of acute non-odontogenic inflammation of the maxillary sinus, the treatment begins with: **A.** empirical antibiotic treatment. **B.** targeted antibiotic treatment.

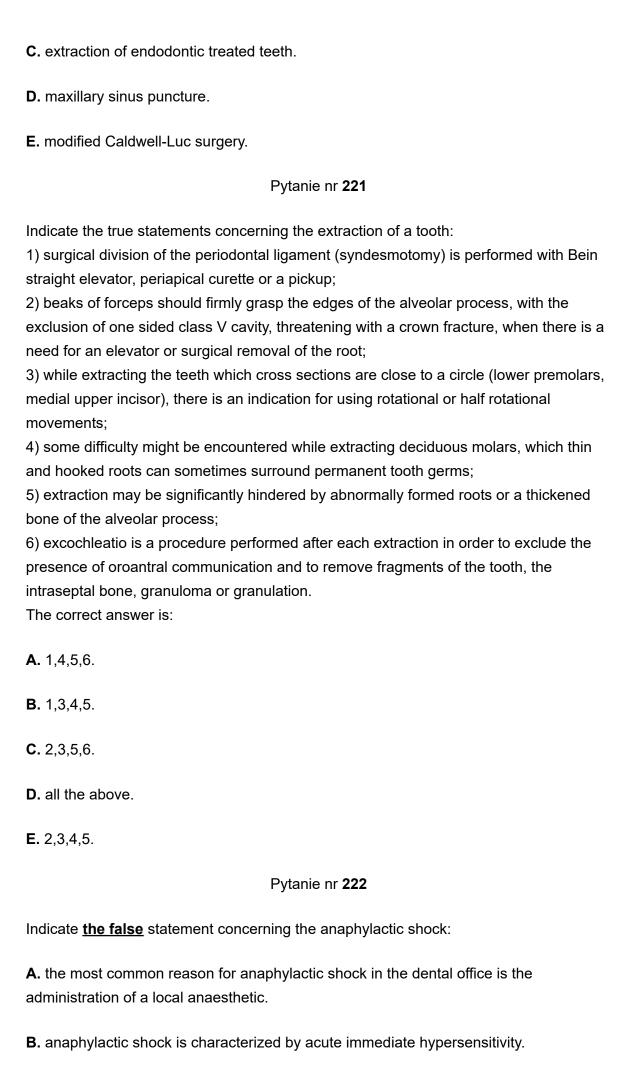

C. in most cases prodromal signs occur which include anxiety, flushing, urticaria and

<b>D.</b> metallic taste may be one of the first symptoms.
<b>E.</b> subsequent symptoms of anaphylaxis include: compensatory increase in blood pressure, bradycardia, bronchospasm.
Pytanie nr 223
In what syndrome of complex craniofacial disorders do the symptoms such as: antimongoidal lid slits, drooping of lateral parts of lower lids, defect or absence of lashes in medial 2/3 or 3/4 part of lower lids, hypoplasia of zygomatic bone and mandible, external and middle ear, macrostomia, high-arched palate, atypical course of hair line on cheeks (tongue shaped) occur?
A. Crouzon syndrome.
B. Apert syndrome.
C. Treacher Collins syndrome.
<b>D.</b> Pierre Robin syndrome.
E. Parry-Romberg syndrome.
Pytanie nr <b>224</b>
A contraindication to the surgical treatment of actinomycosis is its:
A. nodular type.
B. infiltrative type.
C. purulent type.
D. B and C are correct.
E. A, B and C are correct.
Pytanie nr <b>225</b>
Which of the following statements on the palatal abscess are <b>false</b> ?  1) it may occur as a consequence of acute periapical lesions of lateral incisors;  2) infection from premolar roots should be included in its etiology;

3) most common cause is an acute periapical infection in central incisors;

5) orbital abscess and thrombosis of the cavernous space may occur as its

4) it rarely shows characteristics of the subperiosteal abscess;

rash accompanied by intense pruritus.

complication.
The correct answer is:
<b>A.</b> 1,2,3.
<b>B.</b> 2,4,5.
<b>C.</b> 1,2,5.
<b>D.</b> 3,4,5.
<b>E.</b> 1,4,5.
Pytanie nr 226
The submucosal abscess of the oral cavity vestibule compared with the subperiosteal abscess is characterized by:
A. less pain and more palpable fluctuation.
B. stronger pain and less palpable fluctuation.
C. less pain and less palpable fluctuation.
<b>D.</b> stronger pain and more palpable fluctuation.
E. none of the above.
Pytanie nr 227
Indicate the true statements concerning Kuttner tumor:  1) it is a chronic inflammation of the salivary gland;  2) it is sclerosing sialadenitis;  3) it affects most often the parotid gland;  4) during its course the salivary gland is hard and enlarged;  5) microscopic examination distinguishes features of both chronic inflammation and cirrhosis.  The correct answer is:
<b>A.</b> 1,2,3.
<b>B.</b> 3,4,5.
<b>C.</b> 1,2,4,5.
<b>D.</b> 2,4,5.

E. all of the above.
Pytanie nr 228
Local causes of post extraction bleeding include:  1) granulation tissue left in the alveolus;  2) vascular hemorrhagic diathesis;  3) intraosseous haemangioma;  4) arteriovenous fistula;  5) vascular atonia.  The correct answer is:
A. all the above.
<b>B.</b> 1,2,3.
<b>C.</b> 1,4.
<b>D.</b> 1,3,4,5.
<b>E.</b> 3,5.
Pytanie nr <b>229</b>
Melkersson-Rosenthal syndrome is a chronic disease, with periodic exacerbation. Which of the following are characteristic of this syndrome?  1) usually unilateral face oedemas;  2) peripheral palsy of the VII nerve;  3) peripheral palsy of the V nerve;  4) fissured tongue;  5) swelling of the upper lip. The correct answer is:
<b>A</b> 400

**A.** 1,2,3.

**B.** 1,2,4,5.

**C.** 3,4,5.

**D.** 1,3,4.

**E.** all of the above.

# Pytanie nr 230

The impaired effect of local anesthetics in an inflamed tissue is caused by:

- **A.** clogging up the potassium channels of the phospholipid neuronal cell membrane. **B.** inactivation of the sodium-potassium pump. C. excessive accumulation of sodium ions inside the neuronal cell. **D.** escape of potassium ions from the neuronal cell to the extracellular space. **E.** reduced pH of the environment. Pytanie nr 231 A surgical incision of Beauvis type is a cutting performed on the mucous membrane of the alveolar process which: A. runs along the margin of the gums with two vertical cuts in the direction of the ceiling of the vestibule. B. lies within few millimeters of the gingival margin and has two vertical cuts in the direction of the ceiling of the vestibule. **C.** consists of vertical incision and horizontal incision parallel to the gingival margin. **D.** follows along the long axis of the tooth coming to the edge of the gums.
  - **E.** has the basis in the vault of the vestibule and reaches the edge of the gums.

Indicate the **false** statement regarding the radicular cyst:

- **A.** it is always connected with the tooth with necrotic pulp.
- **B.** it occurs more often in the maxilla.
- **C.** it contains characteristic opalescent fluid.
- **D.** it is asymptomatic and usually found accidently on radiographs.
- **E.** if it develops in the area of the mental foramen, it can cause the so called Oppikofer symptom.

#### Pytanie nr 233

Indicate **the false** statements concerning the abscess of the tongue:

- 1) one of its causes is odontogenic infections;
- 2) the abscess of the root of the tongue is incised extra-orally, between the sublingual

fold and alveolar part of the mandible;
3) its symptoms include pain, significant limitation in tongue's movement, speech disorders;
4) such an abscess is incised in a lingual nerve block;
5) inflammation of the sublingual or submandibular salivary gland are among the non-
odontogenic causes.
The correct answer is:
A. all the above.
<b>B.</b> 2,4,5.
<b>C.</b> 1,2,3,5.
<b>D.</b> 1,4,5.
<b>E</b> . 4,5.
Pytanie nr 234
Indicate true statements concerning decortication:
1) it is used in the cases of chronic diffuse osteomyelitis;
2) it consists in removing sequestra, such procedure causes the decompression of the
bone and improves blood circulation in the inflammatory site;
3) during the procedure there is a possibility of collecting material for histopathological
examination;
4) it is so called Obweseger procedure and it can be combined with local antibiotic
implantation.
The correct answer is:
<b>A</b> . 1,3.
<b>B.</b> 1,2,3.
<b>C.</b> 1,2,4.
<b>D.</b> 1,3,4.
E. all the above.
Pytanie nr 235
In a patient with an abscess of the base of the tongue, the incision is performed:
1) along the edge of the tongue;
2) in the oral cavity fundus;

3) extraorally;

4) in local anaesthesia;

5) in general anaesthesia.
The correct answer is:
<b>A.</b> 1,4.
<b>B.</b> 2,5.
<b>C.</b> 1,5.
<b>D.</b> 3,5.
<b>E.</b> 3,4.
Pytanie nr 236
Indicate the false statement regarding salivary gland tumours:
A. their most common location is the parotid gland.
B. majority of the tumors are benign.
C. tumors deriving from small glands are usually malignant.
D. most common tumor of salivary glands is pleomorphic adenoma.
E. most common malignant tumor of salivary glands is Warthin's tumour.
Pytanie nr 237
In the long-term monitoring of controlled diabetes, the evaluated factor that determines the perisurgical procedures before planned tooth extraction (administering prophylactic antibiotics, possible use of an anaesthetic with vasoconstrictors) is:
A. daily glycemic profile.
B. blood glucose curve.
C. fasting glucose level.
<b>D.</b> glycated haemoglobin level (HbA1c).
E. APTT.
Pytanie nr 238

The presence of cholesterol crystals in a punctate of a cystic lesion speaks in favor of the presence of:

B. glandular cyst.
C. dermoid cyst.
<b>D.</b> radicular cyst.
E. none of the above.
Pytanie nr <b>239</b>
X and XII nerve palsy, unilateral paralysis of the pharynx, paralysis and atrophy of the tongue occur in the course of:
A. Sluder's syndrome.
B. Charlin's syndrome.
C. Tapia's syndrome.
<b>D.</b> glossopharyngeal nerve neuralgia.
E. Costen's syndrome.
Pytanie nr <b>240</b>
Indicate the true statements concerning amoxicillin:  1) there is no recorded negative influence of this antibiotic on fetus, that is why it belongs to the A category according to FDA;  2) due to good penetration to bone it is considered the first-line treatment in bone inflammation;  3) in the case of bacterial myocarditis risk in an adult patient with risk factors, it is indicated to administer 2000 mg of amoxicillin per os, an hour before the surgery;  4) amoxicillin is insensitive to beta-lactamase;  5) amoxicillin is the first-line drug in pregnant and breast-feeding women with odontogenic infections.  The correct answer is:
1) there is no recorded negative influence of this antibiotic on fetus, that is why it belongs to the A category according to FDA;  2) due to good penetration to bone it is considered the first-line treatment in bone inflammation;  3) in the case of bacterial myocarditis risk in an adult patient with risk factors, it is indicated to administer 2000 mg of amoxicillin per os, an hour before the surgery;  4) amoxicillin is insensitive to beta-lactamase;  5) amoxicillin is the first-line drug in pregnant and breast-feeding women with odontogenic infections.
1) there is no recorded negative influence of this antibiotic on fetus, that is why it belongs to the A category according to FDA; 2) due to good penetration to bone it is considered the first-line treatment in bone inflammation; 3) in the case of bacterial myocarditis risk in an adult patient with risk factors, it is indicated to administer 2000 mg of amoxicillin per os, an hour before the surgery; 4) amoxicillin is insensitive to beta-lactamase; 5) amoxicillin is the first-line drug in pregnant and breast-feeding women with odontogenic infections. The correct answer is:
1) there is no recorded negative influence of this antibiotic on fetus, that is why it belongs to the A category according to FDA;  2) due to good penetration to bone it is considered the first-line treatment in bone inflammation;  3) in the case of bacterial myocarditis risk in an adult patient with risk factors, it is indicated to administer 2000 mg of amoxicillin per os, an hour before the surgery;  4) amoxicillin is insensitive to beta-lactamase;  5) amoxicillin is the first-line drug in pregnant and breast-feeding women with odontogenic infections.  The correct answer is:

**A.** solitary cyst.

The symptoms of lateral luxation of a tooth **do not** include:

- **A.** widening of the periodontal ligament space visible on the x-ray in occlusal projection.
- **B.** excessive mobility of the tooth.
- C. metallic, high pitch sound on percussion.
- **D.** negative vitality test.
- **E.** all the above are characteristic of this type of trauma.

#### Pytanie nr 242

Local contraindications for tooth removal include:

- 1) chronic ulcerative stomatitis;
- 2) uncontrolled diabetes;
- 3) grade 3 trismus;
- 4) hemorrhagic diseases and diatheses;
- 5) acute infectious diseases;
- 6) teeth located in irradiated tissue.

The correct answer is:

- A. all of the above mentioned.
- **B.** 1, 3, 6.
- **C.** 3, 5, 6.
- **D.** 1, 2, 4, 6.
- **E.** 2, 3, 4, 5.

# Pytanie nr 243

Indicate correct sentences regarding the dentigerous cyst (DC):

- 1) development of DC is influenced by inflammatory factor;
- 2) latin term *cystis follicularis*, which means dentigerous cyst, falsely suggests its development from follicle sac;
- 3) enamel hypoplasia can be an etiopathogenetic factor of inflammatory DC development;
- 4) developmental form of DC prevails in 1st decade of life;
- 5) location of tooth in radiographic image, which causes a structure defect only on one

<b>A.</b> 1, 2, 5.
<b>B.</b> 3, 4, 5.
<b>C.</b> 2, 3, 4.
<b>D.</b> 1, 3, 5.
<b>E.</b> 1, 5.
Pytanie nr <b>244</b>
"It is a benign odontogenic tumor, characterised by high local aggressiveness and diverse clinical and radiological image, sometimes imitating other, significantly more benign lesions. In case of maxillary location, it may have a tendency to infiltrate the cranial base and/or orbit. It is difficult for complete enucleation due to lack of capsule". The abovementioned description concerns:
A. odontogenic fibroma.
B. desmoplastic ameloblastoma.
C. odontogenic myxoma.
D. cementoblastoma.
E. ameloblastic fibroma.
Pytanie nr <b>245</b>
Indicate correct sentences regarding the post-extraction bleeding:  1) suturing the post-extraction wound is a commonly used method in controlling the bleeding in case of hemophilia;
<ul><li>2) the simplest method of stopping the bleeding is to apply pressure;</li><li>3) according to the source of bleeding we distinguish: capillary, venous, arterial and soft tissue or bone bleeding;</li></ul>
4) in case of hemorrhage occurrence after extraction of tooth from the area suspected of haemangioma's presence, directly after the extraction resection of bone subject to lesion should be performed, in dental office;
5) hemostatic drip includes 2 ampoules of E-aminocaproic acid, 2 ampoules of cyclonamine, 100mg of Vitamin C, 100 mg of hydrocortisone in 500 ml of 10% glucose or NaCl solution;
6) multiple extractions and oral mucosa damage are qualified as local indications for

side of tooth, may suggest its lateral position.

The correct answer is:

post-extraction wound suturing.

<b>A.</b> 1, 2, 3.
<b>B.</b> 1, 4, 5.
<b>C.</b> 2, 3, 6.
<b>D.</b> 3, 4, 5.
<b>E.</b> 2, 3, 4.
Pytanie nr <b>246</b>
Occurrence of brown tumours in jaws is a feature of patients:
A. after kidney transplant.
B. with hyperthyroidism.
C. with diabetes.
<b>D.</b> with chronic renal insufficiency.
E. infected with HIV virus.
Pytanie nr <b>247</b>
Indicate correct sentences regarding the dentigerous cyst (DC):  1) there is only one developmental theory of DC, and it is a hemodynamic theory;  2) it most often concerns the lower third molar;  3) it is most frequently diagnosed due to pain in the area of impacted tooth;  4) radiologically it is an osteolytic lesion with osteosclerotic rim around crown of the impacted tooth;  5) in case of a decision to keep the impacted tooth, which crown is covered by DC, the lesion should be enucleated and the tooth observed for period of 100 days for spontaneous eruption.  The correct answer is:
<b>A.</b> 1, 2, 3.
<b>B.</b> 1, 2, 4.
<b>C.</b> 2, 3, 4.
<b>D.</b> 2, 4, 5.

The correct answer is:

Indicate local contraindications for root apex resection:

- **A.** failure in obturation of the apical part of the canal.
- **B.** vertical and horizontal alveolar bone atrophy in the course of periodontal disease.
- C. endodontic file left in the root canal.
- **D.** systemic diseases such as diabetes or renal condition.
- **E.** none of the above mentioned.

#### Pytanie nr 249

Indicate **false** statement concerning the luxation of the mandible:

- **A.** in case of such injury there is no capsule rupture.
- **B.** medial displacement is connected with condylar process fracture.
- **C.** bilateral anterior displacement if most frequent.
- **D.** repositioning of the mandible should be performed as soon as possible.
- **E.** after repositioning, the mandible needs to be immobilised for few days along with administering liquid diet.

### Pytanie nr 250

Choose correct sentences regarding the pleomorphic adenoma:

- **A.** it is called the 'wolf in sheep's clothing' due to its sneaky growth.
- **B.** it derives most often from small salivary glandules.
- **C.** we distinguish two types: high and low grade.
- **D.** it is encapsulated, with cracks, which is highly disadvantageous in terms of treatment.
- **E.** it occurs mainly in males between 40 and 70 years of age.

A. it leads to falsely positive results in diagnostics of oral tuberculosis.
B. results from repeated antibiotic therapy.
C. it refers to microbiological examination.
D. it is used in diagnostics of Langerhans cell histiocytosis.
E. it is observed in the course of chronic bacterial osteitis.
Pytanie nr <b>252</b>
Indicate tumours in which the first symptom is pain:
1) chondrosarcoma;
2) fibrosarcoma of the bone;
3) osteosarcoma;
4) reticulosarcoma;
5) rhabdomyosarcoma;
6) sarcoma.
The correct answer is:
A. all of the above-mentioned.
<b>B.</b> 1,2,4,5.
<b>C.</b> 2,3,4.
<b>D.</b> 4,5,6.
<b>E</b> . 2,4,6.
Pytanie nr <b>253</b>
Which of the above-mentioned tumours developing in the head area are semi-malicious:
1) ameloblastoma;
2) myxoma;
3) odontoma;
4) fibroma;
5) papilloma;
6) pleomorphic adenoma.
The correct answer is:
THE COHECT ANSWEL IS.
<b>A</b> . 1, 3, 4.

The phenomenon of pathomorphosis:

**B.** 1, 2, 6.

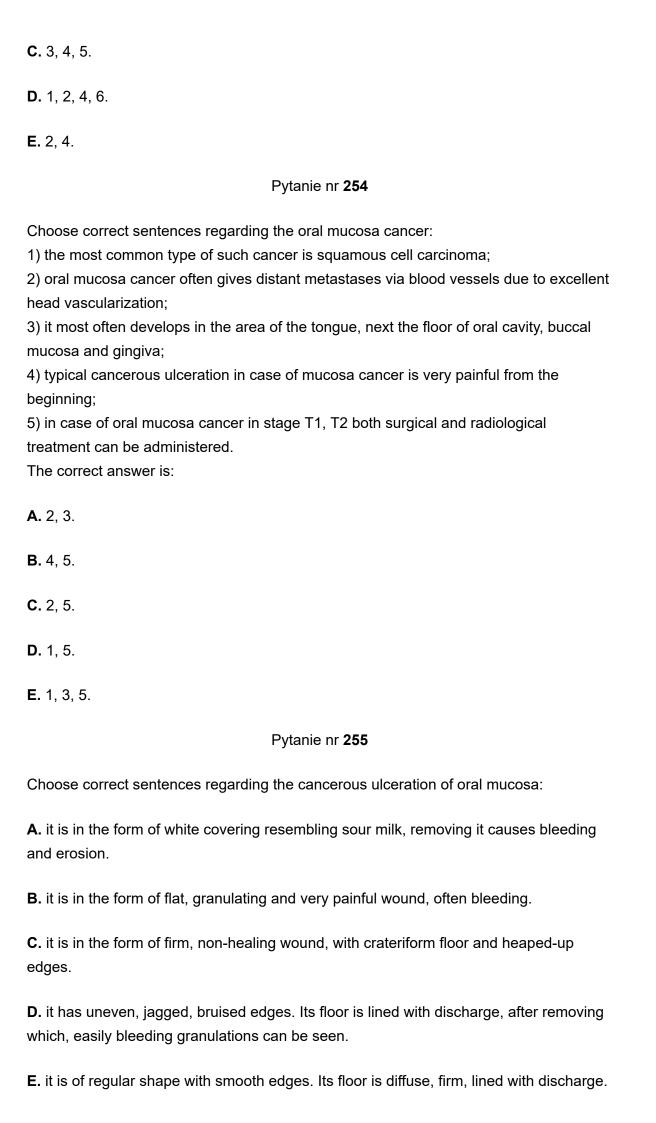

During preparing the patient with vascular diathesis for tooth extraction, it is essential to administer vasoprotective and improving the seal of blood vessels medication. Choose correct sentence/s:

- 1) Vasoprotective effect of vitamin C consists of promoting the conversion of hydroxyproline to proline and hydroxylysine to lysine;
- 2) Vitamin C is introduced to the treatment 7 days before the surgery in a dose of 500 mg per day intraorally;
- 3) Calcium dobesylate increases the capillary resistance and it is recommended in dose of 1000 mg per day intraorally in two split doses, 3 days before the surgery;
- 4) Full effect of etamsylate develops in 4 hours after intraoral intake and results in sealing the endothelium of blood vessels;
- 5) Rutoside activates the enzymes containing ions of copper: hyaluronidase and ceruloplasmin.

The correct answer is:

Α.	1	2,	3
А.	- 1	۷.	J.

**B.** 4, 5.

**C.** only 3.

**D.** 2, 5.

**E.** 3, 4.

# Pytanie nr 257

Choose correct statement concerning the malignant lymph nodes:

- **A.** they are painless, firm and have tendency towards packets.
- **B.** they are painless, firm, develop packets which tend to be mobile towards the base and skin.
- **C.** they are painful to palpation and elastic-hard.
- **D.** they are characterized by tendency towards developing packets, non-movable towards skin and base, in clinical examination they are soft and painful.
- **E.** they tend to slowly enlarge, develop firm, painful packets, in time the covering skin becomes ulcerated with purulent fistulas.

Choose correct statement regarding the tongue cancer: A. in case of T1 or T2 localized in 2/3 of the anterior part of the tongue, intra-tissue therapy is used. **B.** in 1/3 of all cases it develops in the anterior, movable part of the tongue. C. it accounts for 70% of all intraoral cancers. **D.** pain is a late symptom of tongue cancer and occurs when it is significantly advanced. E. in case of such cancer localized in the 1/3 of the posterior part of the tongue, the treatment of choice is excision of half of the tongue along with part of the mouth floor with subsequent resection of mandible and radical lymph node dissection. Pytanie nr 259 Unilateral ichorous discharge from the nose with a blend of blood, gomphiasis of the upper teeth, lacrimation, exopathalmos, and sometimes pain and tingling sensation in the cheek, might be an early symptom of: **A.** pseudocyst of the maxillary sinus. **B.** cancer of the maxillary sinus. C. buccal cancer. **D.** chronic maxillary sinusitis. **E.** acute maxillary sinusitis. Pytanie nr 260 Impression of a foreign body stuck in the throat, increasing difficulties in swallowing, sleep apnea syndrome, blockage of the choanae, voice alteration, tinnitus, are the features of: **A.** cancer of the maxillary sinus. **B.** cancer of the hard palate. **C.** tumour of the parapharyngeal space. **D.** Costen's syndrome. E. Sluder's syndrome.

**E.** metastasis is located in the sentinel node.

Metastases in case of a lip cancer:

- **A.** occur early and localize themselves in submental and submandibular lymph nodes.
- **B.** occur late and localize themselves in submental and submandibular lymph nodes.
- C. occur early and localize themselves in submental and deep cervical lymph nodes.
- **D.** occur late and localize themselves in submental and deep cervical lymph nodes.
- **E.** localize themselves in submandibular and deep cervical lymph nodes.

## Pytanie nr 265

Indicate true statements regarding the lip cancer T<sub>3</sub>N<sub>2ab</sub>:

- **A.** brachytherapy and submandibular lymph node dissection on the side of the tumour is performed.
- **B.** resection and Bernard-Burrow lip reconstruction and submandibular lymph node dissection on the side of the tumour is performed.
- **C.** excision of the tumour and Crile's operation or modified cervical lymph node resection on the side of the tumour and submandibular on the opposite side plus post-surgical radiation therapy is performed.
- **D.** Crile's operation or modified cervical lymph node resection on the side of the tumour and submandibular on the opposite side plus post-surgical radiation therapy is performed.
- **E.** resection and Crile-Bernard-Burrow lip reconstruction or modified cervical lymph node resection on the side of the tumour and submandibular on the opposite side plus post-surgical radiation therapy is performed.

#### Pytanie nr 266

In differential diagnosis of oral lipoma, following lesions should be taken into consideration:

- 1) papillomatous hyperplasia;
- 2) melanocytic lesion;
- 3) Abrikosoff tumor;
- 4) xanthelasma;
- 5) fibrous dysplasia;
- 6) traumatic fibroma;
- 7) Kaposi sarcoma;

<ul><li>8) melanocytic neoplasms;</li><li>9) mucocele.</li></ul>
<b>A.</b> 2,3,4,7,9.
<b>B.</b> 3,6,9.
<b>C.</b> 1,4,5,8.
<b>D.</b> 2,4,7,8.
<b>E.</b> 6,8,9.
Pytanie nr <b>267</b>
Evaluation of cancer advancement, monitoring of treatment with regard to intensity of metabolic rates and extent of neoplastic infiltration, differentiation between surgical or radiotherapy wound and relapse, and finding primary focus in the presence of metastases, is possible with:
A. Scintigraphy.
B. Magnetic Resonance Imagining (MRI).
C. Positron Emission Tomography (PET).
D. Ultrasonography.
E. Computed Tomography (CT).
Pytanie nr 268
Most common location of squamous cell carcinoma of oral mucosa is:
A. lower lip.
B. oral cavity floor.
C. hard palate.
D. tongue.
E. retromolar trigone.
Pytanie nr <b>269</b>

One of postoperative complications of surgical treatment of tongue cancer by complete cervical lymphadenectomy is distorting the patient's figure due to severing the nerve:

A. facial.
<b>3.</b> sublingual.
C. vagus.
<b>D.</b> glossopharyngeal.
E. accessory.
Pytanie nr 270
Development of a lesion of same or similar texture should be treated as new neoplastic disease not a relapse or metastasis if the time elapsed since the termination of oral cancer treatment is:
A. 6 months.
<b>3.</b> 1 year.
C. 3 years.
D. 5 years.
E. 10 years.
Pytanie nr <b>271</b>
Contraindication for surgical treatment of regional metastases of oral cancer to cervical ymph nodes <b>does not</b> include:
A. exposure of distant metastases.
3. infiltration of cranial base, without internal carotid artery.
C. metastases reaching above the clavicle.
D. infiltration of prevertebral fascia and deep prevertebral muscles.
E. B and C are true.
Pytanie nr 272
ndicate correct statement regarding the malignant ameloblastoma (MA):

**A.** It is accepted that development of metastases is most often observed in the course of desmoplastic and solid ameloblastoma (plexiform and follicular type), with the rarest

B. Lung metastases are usually multiple and bilateral.
C. Microscopic image of a mestastasis shows visible cellular atypia.
<b>D.</b> In non-operative management of metastases radio and chemotherapy is used.
E. Its characteristic feature is occurrence of metastases in children and young adults.
Pytanie nr <b>273</b>
The radiographic differential diagnosis of adenomatoid odontogenic tumour (AOT) should include:  1) follicular cyst; 2) ameloblastoma malignum UA; 3) calcifying cystic odontogenic tumour (CCOT); 4) bone cyst; 5) SMA.  Correct answer is:  A. 1,2,4.  B. 1,3,4.  C. 1,2,3.  D. 1,2,5.
Pytanie nr <b>274</b>
In order to painlessly extract first mandibular premolar, it is necessary to anesthetize:  A. inferior alveolar nerve.  B. inferior alveolar and lingual nerve.
C. inferior alveolar, lingual and buccal nerve.
<b>D.</b> inferior alveolar and mental nerve.
E. inferior alveolar, lingual, mental and buccal nerve.
Distance on OZE

occurrence is in case of unicystic ameloblastoma.

The "rule of 80" states that: **A.** 80% of neck masses are of thyroid gland and that 80% are inflammatory infiltration, out of which 80% are of bacterial origin. **B.** 80% of non-thyroid neck masses are neoplastic and that 80% are malignant, out of which 80% are metastases in lymph nodes.

**C.** in elderly, 80% of neck masses are neoplastic and that 80% are benign, out of which 80% are lateral cervical and thyroglossal duct cysts.

**D.** in elderly, 80% of neck masses are neoplastic and that 80% are malignant, out of which 80% is of glandular origin.

**E.** none of the above-mentioned.

### Pytanie nr 276

Choose **false** statements regarding the retromolar trigone cancer:

- 1) trismus develops as a result of pterygopalatine fossa infiltration;
- 2) around 70% of patients reports with metastases to the lymph nodes;
- 3) in case of the T1N0 diagnosis, the treatment consists of lesion incision within the healthy tissues margin;
- 4) relapses occur in 25% of patients, mostly without the possibility of retreatment;
- 5) post-operative complications are often post-radiotherapy trismus and mandible necrosis;
- 6) T1-2N0 lesions prognose around 40% of 5-year survival rate after combined therapy. Correct answer is:
- **A.** 1,2,3,6.
- **B.** 1,3,5.
- **C.** 2,4.
- **D.** 2,4,6.
- **E.** 1,5.

# Pytanie nr 277

Choose false statements regarding the odontomas:

- 1) odontomas belong to the biggest group of odontogenic cancerous tumors, accounting for 67% of this group;
- 2) tumor described in Latin as odontoma compositum, and compound odontoma in English, is a chaotic mass composed of dentin, cementum and enamel, all in incorrect proportions;

- 3) erupted odontoma is considered a variant of compound odontoma;
- 4) the most common location of complex odontoma is lateral part of the maxilla with anterior part of the mandible being the second most common;
- 5) in early stages of complex odontoma development, the radiographic image shows uncharacteristic radiolucency called soft odontoma, which should be differentiated with odontogenic cyst;
- 6) compound odontoma occurs in 1/4<sup>th</sup> of cases before the 20<sup>th</sup> year of age with female predilection;
- 7) radiological image of compound odontoma is characteristic, almost pathognomonic, with round or oval lesion surrounded with radiolucent hem and filled with mass of tiny, often distorted "teeth" (odontoids);
- 8) compound odontomas are very rarely located between the primary tooth root and permanent tooth germ.

Correct answer is:



**B.** 2,4,6,8.

**C.** 1,3,5.

**D.** 2,3,7,8.

**E.** 1,2,3.

#### Pytanie nr 278

Which of the following information concerning the parapharyngeal space and its abscess are true?

- 1) parapharyngeal space is composed of two compartments: posterior and anterior;
- 2) following nerves pass through the parapharyngeal space: facial, lingual, glossopharyngeal, vagus and accessory;
- 3) in case of an abscess of parapharyngeal space, the clinical image is dominated by acute throat pain, radiating towards the ear, trismus and dysphagia;
- 4) in a patient suffering from an abscess of parapharyngeal space, trismus develops due to inflammation of the masticatory muscle;
- 5) abscess of parapharyngeal space may spread to the retropharyngeal space and mediastinum.

Correct answer is:

**A.** 1,3,5.

**B.** 2,3,5.

**C.** 2,4,5.

<b>D.</b> 1,4,5.
<b>E.</b> 2,4.
Pytanie nr <b>279</b>
Solitary bone cyst (SBC) may be diagnosed in all ages and may show no predilection for either males or females. Choose correct statements concerning the abovementioned lesion:  1) most cases are observed in mandible; 2) Vincent symptom may be observed in the course of this lesion; 3) treatment is usually surgical; 4) root resorption is rarely observed; 5) it does not contain soft tissues, only liquid content.  Correct answer is:
<b>A.</b> 1,3,5.
<b>B.</b> 2,3,4.
<b>C.</b> 4,5.
<b>D.</b> 1,2,3.
E. all of the above.
Pytanie nr 280
The most common complications of oral cavity, head and neck radiotherapy are:  1) facial burn;  2) xerostomia due to the salivary gland damage;  3) bacterial and viral infections;  4) caries;  5) bleeding;  6) trismus;  7) osteoradionecrosis.  Correct answer is:
<b>A.</b> 1,2,3,4,5,6.
<b>B.</b> 1,2,3,4,6,7.
<b>C.</b> 2,3,4,5,6,7.
<b>D.</b> 1,2,7.
<b>E.</b> 4,6,7.

#### Gerber's protrusion:

- 1) it is observed during the endoscopy of mesial nasal meatus;
- 2) it may be a symptom of developing incisive canal cyst;
- 3) it is an elevation of the nasal cavity floor caused by developing pathologic lesion;
- 4) it is caused by deformation of maxillary alveolar process due to developing cyst.

The correct answer is:

- **A.** 2, 3.
- **B.** 2, 3, 4.
- **C.** 1, 2, 4.
- **D.** only 3.
- **E.** all of the above mentioned.

#### Pytanie nr 282

Choose **false** statement regarding the radiological diagnostics of Stafne defect (SBD):

- **A.** radiological image requires, first of all, differentiating with metastasis from a focus distant to the mandible.
- **B.** radiological image usually does not show osteoid seam.
- **C.** the MRI is considered more efficient than CT in SBD diagnostics.
- **D.** in a course of SBD, damage of cortical bone from the buccal side may occur, subsequently causing the bone defect to assume tunnel shape.
- **E.** changes caused by depression of the ectopic salivary gland which usually project to the apical area of the incisors or premolars and thus imitate a periapical or radicular cyst.

#### Pytanie nr 283

Choose correct statement regarding the cysts of paranasal sinuses:

- **A.** mucocele (MC) most often develops in maxillary sinuses and ethmoidal cells.
- **B.** postoperative maxillary cyst (PMCs) is considered a pseudocyst.
- C. maxillary sinus mucous retention cyst (RTC) is usually found by accident during

<b>D.</b> maxillary sinus pseudocyst (PC) is characterised by high recurrence rate.
<b>E.</b> treatment of maxillary sinus mucocele consists primarily of conservative treatment in the form of agents supressing mucosal oedema.
Pytanie nr <b>284</b>
In the treatment of sublingual ranula (RA), ≤1% recurrence risk is observed in case of:
A. marsupialization.
B. micromarsupialization.
C. sclerotherapy.
<b>D.</b> removing the whole gland.
E. treatment with botulinum toxin type A.
Pytanie nr <b>285</b>
In the first decade of life, dentigerous cyst (DC) is most often developing in the area of:
A. lower third molar.
B. upper canine.
C. upper third molar.
D. upper central incisor.
E. lower premolars.
Pytanie nr 286
Depending on the extent of infiltration, ameloblastoma classified as B3 is a tumor located:
<b>A.</b> intraosseous with perforation of lamina dura, intact periosteum, in the medial area of mandible, not exceeding the line of both canines.
<b>B.</b> intraosseous with perforation of lamina dura and periosteum and soft tissue infiltration, occupying one or two anterior or two posterior quadrants of both jaws.

C. completely intraosseous, with no perforation of lamina dura, unilaterally in the

mandible ramus and body, not exceeding the canine line on the same side.

radiographic examination performed due to general dental reasons.

**D.** intraosseous with perforation of lamina dura and periosteum, no soft tissue infiltration, occupying half of the mandible (ramus, body), exceeding the central line, but not exceeding the line of canine on the opposite side.

**E.** intraosseous with perforation of lamina dura, occupying two quadrants of the same jaw (anterior and posterior).

# Pytanie nr 287

Due to the possible risk of malignancy towards ameloblastic fibrosarcoma, the resection margin in the treatment in case of a recurring of ameloblastic fibroma, is:

- **A.** 2-3 mm.
- **B.** 5 mm.
- **C.** 10 mm.
- **D.** 15 mm.
- **E.** 20-30 mm.

#### Pytanie nr 288

Choose **false** statement regarding the cementoblastoma:

- **A.** it is characterised by slow, however unlimited, growth potential.
- **B.** it may involve an impacted tooth.
- **C.** in case of each cementoblastoma suspicion, it is essential to perform histopathologic examination and CT.
- **D.** it can be classified to the locally invasive tumors group.
- **E.** treatment of a small lesion may consist in RCT of a tooth and subsequent lesion enucleation and apex resection.

#### Pytanie nr 289

Choose correct statements regarding the primary ameloblastic carcinoma (ACp):

- 1) bone resection with 1 cm margin is the treatment of choice;
- 2) ACp is characterized by high radiosensitivity;
- 3) mortality rate is 31% and relapse rate is 33%;
- 4) it is most often observed in second and third decade of life;
- 5) it is the most common in midmaxillary region;

- 6) first and early symptom of tumor development is maxillary bone expansion, usually accompanied by pain, trismus, displacement and mobility of the teeth, and also dysphonia;
  7) pathologic fracture of the mandible is rarely observed;
  8) metastases usually concern the cervical and pulmonary lymphatic system.
  The correct answer is:

  A. 1,2,3,4,5.
- **B.** 2,3,5,6,8.
- **C.** 1,4,5,7.
- **D.** 3.6.8.
- **E.** 2,5,6,8.

"This tumor develops almost only intraosseous. We distinguish two types: follicular and not containing a tooth germ. Its radiological image matches a finely limited, unilocular radiolucency in the jaw. Usually, inside the tumor an impacted tooth may be observed. In more than 60% of intraosseous cases, delicate, scattered, radiopaque "patches" may be observed, which correspond to the calcified elements of the tumor. Such symptom is observed on intraoral radiographs, but not OPGs". The above-mentioned description refers to:

- A. multicystic ameloblastoma.
- B. ameloblastic fibroma.
- C. calcifying epithelial odontogenic tumour.
- D. squamous odontogenic tumour.
- **E.** adenomatoid odontogenic tumour.

#### Pytanie nr 291

Choose correct statement regarding the biopsy:

- **A.** in excisional biopsy, the most commonly a lens shaped incision is used in order to facilitate the suturing.
- **B.** each lesion non-healing spontaneously in 2-3 weeks' time, looking like oral mucous membrane ulcer, calls for excision biopsy.

C. during incisional biopsy of superficial soft tissues, it is mandatory to thoroughly suture the wound. **D.** core needle biopsy allows only for aspiring single cells. E. core needle biopsy can be falsely positive due to the possibility of aspiring tissues from outside the tumour. Pytanie nr 292 "Such lesion has the form of whitish or pink nodule, cauliflower or granular shaped. It is mostly single and without pain. It may spontaneously regress but may also undergo metaplastic transformation. It is linked with HPV infection". The above-mentioned description refers to: A. hemangioma. **B.** inverted papilloma. **C.** exophytic papilloma. **D.** desmoplastic fibroma. E. schwannoma. Pytanie nr 293 "Such technique is indicated in case of an overgrown frenum of upper lip with major attachment on the labial side. It allows also for performing the vestibular deepening in more predictable way; however, the healing is secondary and associated with higher discomfort for the patient". The above-mentioned description refers to: **A.** excision of the frenum using CO<sub>2</sub> laser. **B.** frenectomy combined with epithelial-connective tissue graft. C. excision of the frenum via lens shaped incision of the mucosa, connective tissue and muscles. **D.** frenectomy combined with V-plasty. **E.** frenectomy combined with Z-plasty. Pytanie nr 294 Symptoms of an abscess of submandibular space include:

1) shimmying;

2) severe trismus;
3) dysphagia;
4) tenderness of masseter
5) acute pain
6) oedema of mandibular angle;
7) tense and reddened skin.
The correct answer is:
<b>A.</b> 2, 3, 4, 7.
<b>B.</b> 1, 2, 3, 5.
<b>C.</b> 1, 4, 5, 7.
<b>D.</b> 4, 5, 6, 7.
<b>E.</b> 2, 4, 5, 6.
Pytanie nr 295
Within the parapharyngeal space, most often occur:
A. tumours deriving from parotid gland.
B. neurogenic tumours.
C. lymphomas.
<b>D.</b> inflammatory tumours.
E. metastatic tumours.
Pytanie nr <b>296</b>
Choose <u>false</u> statement regarding the metastases to cervical lymph nodes:
<b>A.</b> the longer the primary focus is not found during observation, the better the prognosis.
B. most metastases concern the adenocarcinoma.
<b>C.</b> open biopsy of a lymph node is performed only when the lymph nodes are fused together with surrounding tissues, especially with cervical vessels.
<b>D.</b> for the node to be palpable, it must be at least 10 mm in diameter.
E. fixed node indicates that the neoplastic growth caused the breach of its capsule and

infiltration of surrounding tissues.

"Such benign neoplasms develop in adults in the vestibule of the oral cavity due to prolonged irritation. They may appear symmetrically on both maxillary tuberosities, hindering the prosthetic treatment. Their occurrence may be connected with difficult eruption of upper third molars, and also their caries". The above-mentioned description refers to:

A. fibromatous epulis.

B. papilloma.

C. lobular fibroma.

E. keratoacanthoma.

# Pytanie nr 298

Webster reconstruction is a method used in the treatment of which cancer:

**A.** oral part of the tongue.

B. buccal mucosa.

**D.** neurofibroma.

C. hard palate.

D. lip.

**E.** lower gingiva.

# Pytanie nr 299

Which features are common for both orbitozygomatic and zygomaticomaxillary complex fractures?

- 1) orbital floor fracture;
- 2) maxillary alveolar process breaking;
- 3) mandible abduction impairment;
- 4) common extraocular or intraocular injuries;
- 5) paresthesia of the area innervated by infra-orbital nerve.

The correct answer is:

**A.** 1,2.

**B.** 2,4.

<b>C.</b> 1,4.
<b>D.</b> 2,3.
<b>E.</b> 3,5.
Pytanie nr <b>300</b>
Choose correct statement regarding non-steroidal inflammatory drugs qualified to the selective inhibitors of COX-2 group:
<b>A.</b> due to increased risk of cardiovascular complications, drugs belonging to this group need to be cautiously administered in patients with coronary heart diseases.
<b>B.</b> they constitute a subgroup of NSAIDs with highest drug-induced digestive tract damage risk.
<b>C.</b> due to their antiaggregant properties, their routine administration in treatment of postoperative pain in oral surgery is not recommended.
<b>D.</b> drugs belonging to this group should be administered with extreme caution due to their adverse pharmacodynamic profile (thin boundary between the therapeutic and toxic dose).
<b>E.</b> they should be administered with caution in patients with compromised liver function, due to the possibility of temporary increase of liver enzymes activity.
Pytanie nr <b>301</b>
"Horizontal incision performed within 2 mm from the floor of gingival fissure or periodontal pocket within attached gingiva and related with its arched shape to the course of gum line. Releasing of the flap occurs due to two vertical incisions performed usually in the distance of 1-2 teeth from the pathologic lesion. Such incision requires optimal width of the keratinized gingiva of 4-5 mm". The above-mentioned description refers to the following flap:
A. Beavius.
B. Luebke-Ochsenbein.
C. Reinmoller.
D. Partsch.
E. Pichler.

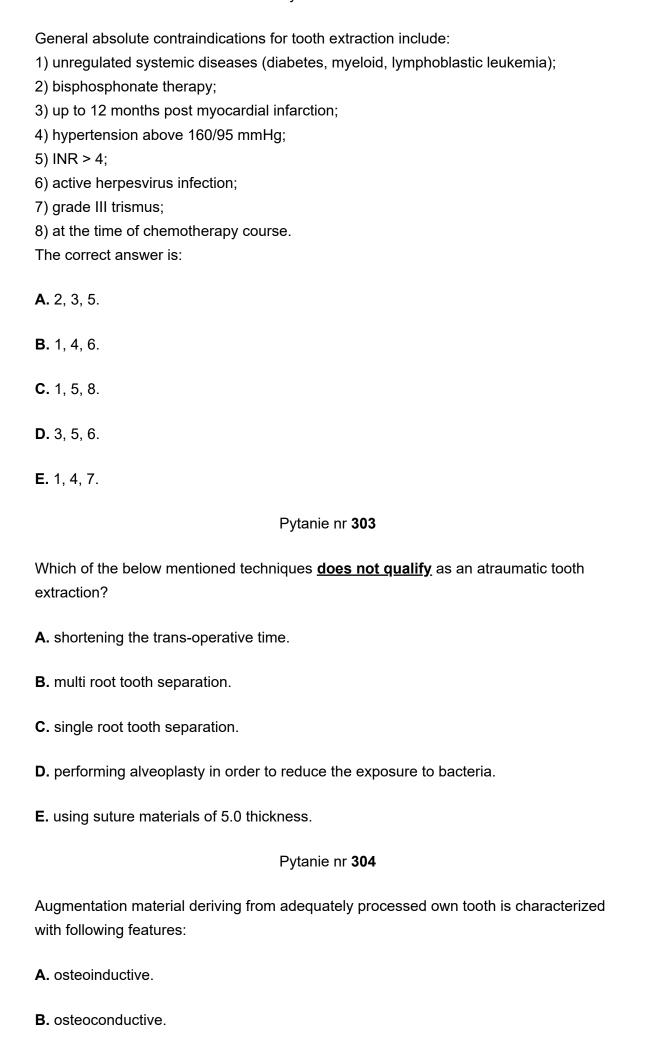

- **C.** osteogenic.
- **D.** A and B are true.
- **E.** A, B and C are true.